New Perspectives on Pheochromocytoma and Paraganglioma: Toward a Molecular Classification

Joakim Crona,^{1,2} David Taïeb,³ and Karel Pacak¹

¹Section on Medical Neuroendocrinology, Eunice Kennedy Shriver National Institute of Child Health and Human Development, National Institutes of Health, Bethesda, Maryland 20892; ²Department of Medical Sciences, Uppsala University, Akademiska Sjukhuset Ing. 78, 75185, Uppsala, Sweden; and ³Department of Nuclear Medicine, La Timone University Hospital, European Center for Research in Medical Imaging, Aix Marseille Université, 13385, Marseille, France

ABSTRACT A molecular biology-based taxonomy has been proposed for pheochromocytoma and paraganglioma (PPGL). Data from the Cancer Genome Atlas revealed clinically relevant prognostic and predictive biomarkers and stratified PPGLs into three main clusters. Each subgroup has a distinct molecular-biochemical-imaging signature. Concurrently, new methods for biochemical analysis, functional imaging, and medical therapies have also become available. The research community now strives to match the cluster biomarkers with the best intervention. The concept of precision medicine has been long awaited and holds great promise for improved care. Here, we review the current and future PPGL classifications, with a focus on hereditary syndromes. We discuss the current strengths and shortcomings of precision medicine and suggest a condensed manual for diagnosis and treatment of both adult and pediatric patients with PPGL. Finally, we consider the future direction of this field, with a particular focus on how advanced molecular characterization of PPGL can improve a patient's outcome, including cures and, ultimately, disease prevention. (*Endocrine Reviews* 38: 489 – 515, 2017)

heochromocytomas (PCCs) and paragangliomas (PGLs), commonly denoted PPGLs, are known to physicians as the "great mimickers" because of their variable symptoms (1). PPGLs are also recognized to have the highest degree of heritability of any endocrine tumor type (2). An additional layer of complexity can be attributed to the extensive genetic heterogeneity found in between patients. There are at least 12 different genetic syndromes, 15 well-characterized PPGL driver genes, and an increasing number of potential disease-modifying genes (2-4). Together with reduced costs and increasing availability of DNA sequencing, an increasing proportion of patients with PPGL are now undergoing genetic screening and will soon ask, "What do my genetic results mean for my health?"

Meanwhile, new diagnostic techniques and therapies have been introduced for PPGL: biochemical workup with 3-methoxytyramine; ⁶⁸Ga-DOTA somatostatin analogs used with positron emission tomography (PET)/computed tomography (CT) for localization and staging; temozolomide, sunitinib, high-potency ¹³¹I-metaiodobenzylguanidine (MIBG; Ultratrace); and ⁹⁰Y- or ¹⁷⁷Lu-coupled somatostatin analogs for treatment of nonresectable disease. At first glance, this combined clinical and biological heterogeneity increases the complexity of PPGL management, especially in patients with rare genetic syndromes. Therefore, we have placed our emphasis on the cluster approach, which divides PPGL into groups with alike pathogenesis and biology. These clusters can act as a guide for how to think about and approach PPGL personalized care and treatment. The pan-molecular characterization of the Cancer Genome Atlas (TCGA) has provided us with the most sophisticated molecular taxonomy to date (3) (Fig. 1, Table 1):

- 1. **Pseudohypoxia** group can be divided into at least two subgroups: tricarboxylic acid (TCA) cycle–related, containing germline mutations in succinate dehydrogenase subunits *SDHA*, *SDHB*, *SDHC*, and *SDHD* as well as *SDHAF2* (*SDHx*), assembly factor of the succinate dehydrogenase complex, and *FH*, a second enzyme in the TCA cycle; and *VHL/EPAS1*-related, with somatic and germline mutations.
- 2. Wnt signaling group includes newly recognized somatic mutations in *CSDE1* as well as somatic gene fusions affecting *MAML3*.

ISSN Print: 0163-769X ISSN Online: 1945-7189 Printed: in USA Copyright © 2017 Endocrine Society Received: 21 March 2017 Accepted: 1 August 2017 First Published Online: 4 August 2017

ESSENTIAL POINTS

- There are at least 12 genetic syndromes with predisposition of PPGL
- The Cancer Genome Atlas (TCGA) molecular taxonomy divides these patients into three main disease clusters: (1) pseudohypoxic, (2) Wnt-signaling, and (3) kinase-signaling
- Each cluster has a unique molecular-clinical-biochemical-imaging phenotype, which can be used to personalize care; precision medicine and targeted therapies
- Ongoing clinical trials investigate the hypothesized impact of PPGL biology in predicting treatment response
- Improved understanding of molecular biology provides several theoretical opportunities for primary prevention
- 3. **Kinase signaling** group consists of germline or somatic mutations in *RET*, *NF1*, *TMEM127*, *MAX*, and *HRAS*.

After summarizing the recent updates in PPGL, we provide a synthesis for molecular biology, clinical, biochemical, and imaging classifications in 2017. Relevant examples of how these biomarkers can help personalize the care of patients with PPGL are provided. We are attempting to replace the vertical thinking approach to these diagnoses with a horizontal thinking approach, which looks at various analogies and parallels among all hereditary types of PPGLs. Such knowledge is then translated into personalized care and treatment. Finally, we outline future directions of the field, including how a precision medicine mindset could provide prevention of PPGL.

Background

PPGL epidemiology and heritability

The overall yearly incidence of PCC is estimated to be between 2 and 8 cases per million (6, 7). About 10% to 20% occur in pediatric patients (8, 9), with metastatic disease seen in 5%–20% of PCCs and in 15% to 35% of sympathetic PGLs (10–12). According to these numbers, we have approximated the yearly incidence of PPGLs in the United States to between 1000 and 2000 cases (13), including 100 to 200 pediatric patients and 100 to 200 with metastatic disease (14). However, these studies are outdated, and the numbers presented here should be interpreted with caution.

Recently, the proportion of patients with hereditary PPGL was estimated to be as high as 40%, reflecting a steady increase in the number of susceptibility loci. About 12% to 16% of PPGLs are expected to have SDHx or FH mutations, including mainly PGLs (22% to 70%) (15-21). The proportion of SDHx mutations among metastatic tumors is the highest among all hereditary PPGLs, being estimated at 43% to 71% in adults and 70% to 82% in pediatric patients (11, 22, 23). Between 1% and 13% of PPGLs have germline VHL mutations (18, 19, 24-26), whereas the cumulative frequency of RET, NF1, TMEM127, and MAX is reported to between 1% and 11% (18, 19, 24, 26, 27). Thus, in the United States, about 400 to 800 PPGLs could occur yearly in a heritable context (12, 16, 28-30). In total, the TCGA project identified a driver mutation or gene fusion in 73% of PPGLs: 27% as part of a genetic predisposition syndrome, harboring a germline mutation, and 46% as a somatic mutation in patients with sporadic disease (3).

Outcome

Catecholamine excess, local growth, and metastatic disease all contribute to increased morbidity and mortality in

patients with PPGL (31-38). Those with sympathetic PPGLs have an almost 10 times higher incidence of cardiovascular events before their diagnosis (38). However, mortality is caused mainly by metastatic disease, which is associated with a 5-year survival rate of 40% to 95% in adults (14, 22, 38, 39) and 98% [95% confidence interval (CI) 84% to 100%] in children (12). For SDHB carriers in a metastatic setting, the 5- and 10-year survival rates were 36% to 92% and 76%, respectively (22, 28, 35, 40). For pediatric SDHB carriers, the 5- and 10-year survival rates were similarly estimated at 96% (12). Although SDHD carriers often suffer morbidity from growth and intervention of head and neck (HN) PGLs (41), mortality has not been shown to be substantially increased (37). In a study of 275 SDHD carriers, only 2 out of 18 deaths were related to PPGL, not statistically different from the control population (37). Nevertheless, the majority of glomus jugulare PGLs occur in SDHD carriers, and these tumors can be particularly problematic, causing morbidity due to a mass effect after enlarging only a few millimeters. From our experience, those that do not respond to radiotherapy or chemotherapy may cause severe morbidity or even death (41). Carriers of VHL mutations have a reduced life expectancy of 60 to 65 years. However, PPGLs were classified as the cause of death in only 2% of patients with von Hippel–Lindau (VHL) syndrome (1/67) (42). This rate is similar to that of patients with multiple endocrine neoplasia type 2 (MEN2), where PPGLs were not associated with decreased survival (43).

A three-cluster molecular taxonomy of PPGL

Researchers have long attempted to group PPGLs based on biology, and the results are uniform, with a few exceptions. We considered the results presented by TCGA as the most reliable analysis yet. But in a few Figure 1. Different PPGL molecular subgroups with corresponding driver mutations and a proportion of hereditary disease in the respective cluster. TCA cycle–related mutations include SDHA, SDHB, SDHC, SDHD, SDHAF2, and FH genes. MYC, c-MYC induced pathways; MAPK, mitogen-activated protein kinase cascade; mTOR, the mammalian target of rapamycin pathway. Anatomic figure was adopted and modified from Lips *et al.* (5).

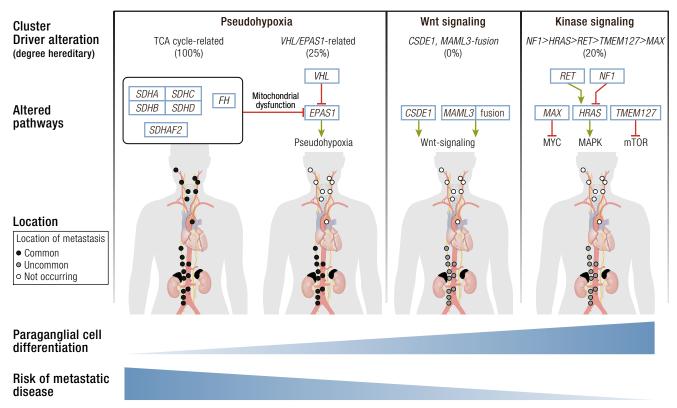

© 2017 Endocrine Reviews ENDOCRINE SOCIETY

instances where there are minor discrepancies with previous data, we tried to put TCGA into the context of the established literature and evidence.

Pseudohypoxic PPGL

This group of PPGL has a pathological hypoxic response due to stabilization of hypoxia-inducible factors (HIFs) under normal oxygen pressure. Two principally different mechanisms subdivide pseudohypoxic PPGLs into TCA cycle-related oncometabolite accumulation and *VHL/EPAS1* related direct disturbance in HIF turnover.

Pseudohypoxic PPGL, TCA cycle-related. This type involves genes in the TCA cycle; a majority of patients have familial PGL associated with mutations in *SDHA* (44), *SDHB* (45), *SDHC* (46), *SDHD* (47), and *SDHAF2* (48), respectively. *SDHA-D* encodes subunits of the succinate dehydrogenase complex that catalyzes oxidation of succinate to fumarate and participates in the respiratory electron transfer chain (complex II). A small minority of pseudohypoxic PPGLs have the hereditary leiomyomatosis and renal cell cancer syndrome caused by pathogenic mutations in *FH*, encoding fumarate hydratase (49). This enzyme catalyzes the subsequent reaction in the TCA cycle, conversion of fumarate to malate. Constitutional mutations in *MDH2*,

encoding malate dehydrogenase, were recently reported in a single family with PGLs (50). Malate dehydrogenase catalyzes the conversion of malate to oxaloacetate in the TCA cycle. Truncating mutations in genes encoding these three enzymes cause an oncometabolite accumulation of succinate (*SDHx*), fumarate (*FH*), and malate (*MDH2*). These metabolites have oncogenic effects through inhibition of enzymes involved in cell signaling and chromatin maintenance (20, 49–51).

Pseudohypoxic PPGL, *VHL* and *EPAS1***related.** Ninety-five to 100% of patients who have VHL syndrome show pathogenic mutations in *VHL* (52, 53). The key pathogenic mechanism of this genetic syndrome is stabilization of HIF proteins, which results in a pseudohypoxic state (reviewed in ref 54). Activated HIF alters transcription of target genes, which results in increased angiogenesis as well as cellular proliferation and reduced apoptosis.

Patients with germline or mosaic gain-of-function mutations in *EPAS1* have PPGL-somatostatinomapolycythemia syndrome (Pacak–Zhuang syndrome) (55, 56). Similar to *VHL*-mutated PPGLs, those with *EPAS1* mutational backgrounds have increased transcription of HIF-2 α target genes (55). However, it was recently proposed that *EPAS1*-related PPGLs have a unique molecular signature (57). There were

Table 1. PPGL Clusters and Driver Genes

Molecular Clusters	Proportion Hereditary	Official Symbol	Official Full Name	Туре	Germline/Somatic
Pseudohypoxia TCA cycle–related (10%–15% of PPGLs)	~100%	SDHA	Succinate dehydrogenase complex flavoprotein subunit A	TS	Germline
		SDHB	Succinate dehydrogenase complex iron sulfur subunit B	TS	Germline
		SDHC	Succinate dehydrogenase complex subunit C	TS	Germline (genetic/ epigenomic)
		SDHD	Succinate dehydrogenase complex subunit D	TS	Germline
		SDHAF2	Succinate dehydrogenase complex assembly factor 2	TS	Germline
		FH	Fumarate hydratase	TS	Germline
Pseudohypoxia, VHL/EPAS1-related	25%	VHL	Von Hippel–Lindau tumor suppressor	TS	Germline/somatic
(15%–20% of PPGLs)		EPAS1	Endothelial PAS domain protein 1	OG	Postzygotic/somatic
Wnt signaling (5%–10% of PPGLs) ^a	0%	CSDE1	Cold shock domain containing E1	TS	Somatic
		MAML3	Mastermind like transcriptional coactivator 3	OG, fusion	Somatic
Kinase signaling (50%–60% of PPGLs)	20%	RET	Ret proto-oncogene	OG	Germline/somatic
		NF1	Neurofibromin 1	TS	Germline/somatic
		MAX	MYC-associated factor X	TS	Germline/somatic
		TMEM127	Transmembrane protein 127	TS	Germline
		HRAS	HRas proto-oncogene, GTPase	OG	Somatic

Abbreviations: OG, oncogene; TS, tumor suppressor. [°]Reported only in (3).

> different activations of genes associated with HIF transcription, oxidative phosphorylation, and angiogenesis compared with *VHL*- and *SDHx*-related PPGLs (57). Therefore, we propose that *VHL* and *EPAS1* may be subdivided as two special subgroups in the future.

> Constitutional mutations in *EGLN1* (57) and *EGLN2* (59) occur in a small proportion of patients and are also thought to predispose patients to PPGLs. Rarely, patients with *EGLN1* and *EGLN2* mutations may present with polycythemia, but they do not display other characteristics of VHL syndrome. We believe that the role of these genes in the development of PPGL must be further clarified.

Wnt signaling PPGL

All patients who presented with Wnt signaling PPGL had sporadic disease, with the mutation occurring exclusively in tumor cells. It is associated with mutually exclusive somatic mutations in *CSDE1* or somatic gene fusions *UBTF-MAML3* that cause activation of the Wnt and Hedgehog signaling pathways (3). It was proposed that this category results in more aggressive PGGLs, because some of these patients presented with recurrence and metastasis (3).

Kinase signaling PPGL

The most common hereditary syndrome in this subgroup is MEN2, which occurs as a result of gain-offunction mutations in RET (60, 61). A minority of cases have neurofibromatosis type 1 (NF1), related to pathogenic mutations in NF1 (62), as well as familial PPGL related to TMEM127 (63) or MAX (64), These cases are linked to activation of kinase signaling pathways; RAS-RAF-MEK (RET) (65), NF1 (66), PI3K-AKT-mTOR (RET) (67), TMEM127 (63, 68), and MYC-MAX (MAX) (69). HRAS is now a validated driver event in PPGL pathogenesis, but it occurs exclusively as somatic gain-of-function mutations in sporadic cases (3, 70). A small minority of PPGLs show potential driver mutations in FGFR1 (somatic), KIF1B (germline + somatic), and MET (somatic) (3, 19, 71-73). We believe that the role of these genes in development of PPGL must be further clarified.

The TCGA effort suggested that a minority of PPGLs share a signature of cortical admixture (3). Currently, it is under debate whether this signature represents a distinct biological entity or is an artifact from impure tumor samples. Furthermore, Flynn et al. identified a MAX-like cluster, in two separate cohorts, that are not reported in the TCGA data (74). Similar to the MAX-like cluster, the Wnt signaling subgroup also has intermediate PNMT expression. The overlap between these two clusters remains to be clarified (R. Tothill, personal communication). In the TCGA article, two MAX-mutated tumors were assigned to the cortical admixture subgroup. This assignment contradicts previous findings, and we believe that it is a likely result from the contamination of nontumoral cells that became evident through histopathological and genomic analyses (74).

PPGL biology: a bird's-eye view

Most PPGLs exhibit a low rate of point mutations, with a mean of 0.67 mutations per megabase (3). The mutation signature is predominantly age related, without traces of external mutagens (3, 71, 74). As recently identified in the TCGA data, the burden of somatic point mutations observed in PPGLs is between neuroblastoma (median 0.3 somatic mutations per Mb) and adrenocortical carcinomas (median 0.9 somatic mutations per Mb) (75, 76). However, cancers that are exposed to external mutagens, such as melanoma and lung adenocarcinoma, have a much higher mutation rate (about 20-fold) (76). A few outliers among PPGLs had a hypermutator phenotype related to defects in DNA repair (71). TCGA revealed that somatic mutation burden is associated with aggressive PPGL (3). Fifteen principal driver genes may cause PPGL through germline, postzygotic, or somatic (restricted to tumor cells) mutations. Somatic mutations in another five genes-ATRX (77), KMT2D (78), SETD2 (72), TERT (79), and TP53 (71)-have a proposed synergistic impact on PPGL tumorigenesis, some of which coexist with aggressive disease (2, 3, 80). The TCGA data set was also able to confirm previously described somatic copy number alterations, with distinct patterns depending on gene mutations: 1p deletion (pseudohypoxia TCA cycle-related and kinase signaling), 3p and 11p deletions (pseudohypoxia VHL-related), and 3q deletions (kinase signaling) (3, 71, 81). A novel finding in TCGA was PPGL with genome doubling that occurred preferentially in pseudohypoxic VHL/EPAS1-related PPGL (3).

The degree of DNA methylation among PPGLs is of great interest because it ranges from global hypomethylation to global hypermethylation and is strongly associated with disease clusters (3, 49, 82, 83). Pseudohypoxic TCA cycle–related PPGLs exhibit DNA hypermethylation, and pseudohypoxic *VHL*and *EPAS1*-related PPGLs show intermediate DNA methylation (3, 49, 82–84). This finding is in contrast to Wnt and kinase signaling clusters that show DNA hypomethylation (3, 49, 83, 84). With varying results, these data call into question the role of hypermethylation in PPGL local aggressiveness.

However, it was the distinct gene expression profiles that first led researchers to the discovery that PPGLs separate into groups with varying biology (85, 86). The transcriptome of the pseudohypoxic cluster reflects increased activity of HIF transcription factors, with differential expression of target genes involved in glycolytic metabolism and angiogenesis (3, 26, 85). The somatostatin receptor (SSTR) 2A is also expressed heterogeneously in PPGLs, especially in those of the TCA cycle-related pseudohypoxic subtype, which have ubiquitously high expression (87-89). Similar to gastroenteropancreatic and bronchial neuroendocrine tumors, somatostatin receptor imaging first proved itself on scintigraphy that was gradually replaced by the superior ⁶⁸Ga-tetraazacyclododecane tetraacetic acid-octreotate (DOTATATE) PET/CT scan (90-95). Furthermore, pseudohypoxic TCA cycle-related PPGLs show a low cell differentiation, often with a decrease or absence of key enzyme in catecholamine metabolism (96). This finding translates into purely noradrenergic or dopaminergic phenotypes together with a lower overall content of catecholamines (97-99). Unlike the other clusters, a portion of pseudohypoxic TCA cycle-related PPGLs belongs to the parasympathetic cell linage (100). Pseudohypoxic VHL-related PPGLs also have an intermediate catecholamine synthesis phenotype and are strictly noradrenergic (96, 99). Wnt and kinase signaling PPGLs both show increased neuronal differentiation and represent a more ultimate cell differentiation (3, 26). Their most prominent characteristic is expression of PNMT, which facilitates synthesis of epinephrine from norepinephrine (86). A subgroup of kinase-signaling PPGLs are linked to MAX mutations and exhibit a lower concentration of epinephrine because of the depressed expression of the PNMT enzyme (69). Similarly, PPGLs of the Wnt signaling cluster identified in the TCGA project were also characterized by depressed PNMT expression (3). Whether these differences in methylomics and transcriptomics between clusters reflect distinct disease-causing mechanisms or mirrors separate cells of origin is not understood.

Altered metabolism is a key feature of pseudohypoxic PPGLs (101). In these tumors, inhibition of the TCA cycle results in rewired glucose and amino acid metabolism and has yet to be exploited therapeutically (102). However, the pseudohypoxic phenotype (seen in both TCA cycle and *VHL/EPAS1* subtypes) has been linked to the Warburg effect, with downregulation of respiration and the preferential use of glycolysis, despite normal supply in oxygen (aerobic glycolysis), to generate energy (103). This results in increased glucose consumption that can be exploited for diagnostic purposes (104, 105). "It was the distinct gene expression profiles that first led researchers to the discovery that PPGLs separate into groups with varying biology." In the last 15 years, it has become evident that to fully understand PPGL, physicians and scientists need to analyze them using the cluster hypothesis (2, 4). These molecular clusters provide an essential framework for improved understanding of the different clinical characteristics of the 12 PPGL syndromes. The aim of the research community has been clear: to move beyond the restricted use of PPGL biology in genetic counseling to improve diagnosis, treatment, follow-up, and prevention.

Clinical introduction

PPGLs are clinically heterogeneous in four major attributes. The first, anatomic location, classifies cases as PCCs, originating from the adrenal medulla, or PGLs originating from extra-adrenal chromaffin cells or paraganglia (106). The symptoms caused by local growth vary widely; the most prominent are pain and nerve paralysis from HN PGLs. The second attribute comes from catecholamine synthesis and release, which are inherently linked to cell differentiation (86, 96, 107). Catecholamine release causes clinical hallmarks such as hypertension and tachycardia, as well as more diffuse symptoms that are indistinguishable from those of common stress disorders, such as headache, palpitations, and sweating (108). Location and catecholamine spectrum are used to classify PPGLs accordingly to developmental origin, into parasympathetic and sympathetic tumors (106). Sympathetic PPGLs have ubiquitous distribution from the skull base to the pelvic floor, whereas parasympathetic PGLs commonly occur in the HN region, and rarely in the thorax. There is no well-accepted grading system, and metastatic tumors are recognized by the presence of PPGL cells in nonchromaffin organs. The fourth and most constantly updated attribute is the genetic context, which shows a steadily increasing influence on both diagnostic and therapeutic algorithms (2). In the context of genetic susceptibility, PPGLs are diagnosed at an earlier age and have a higher degree of multifocal disease. The different genetic syndromes display various profiles of PPGL localization and paraganglial cell differentiation (Fig. 2, Table 2). PPGLs are associated with symptoms that occur as a direct or indirect effect of an increased synthesis and release of catecholamines (108). However, as previously discussed, among hereditary PPGLs from the pseudohypoxic cluster, the catecholamine-related symptoms are less pronounced (97, 109).

A 2017 Classification of PPGL

New systems for PPGL classification and staging were recently presented by the World Health Organization (WHO) and the American Joint Committee on Cancer (AJCC). We present these current classifications and propose additional disease hallmarks that greatly contribute to a precision medicine decision-making process in the diagnosis and treatment of patients with PPGL (Table 3, Fig. 3).

Current

The 2017 WHO of adrenal tumors classification recognize anatomic criteria for PPGL classification (106, 110):

- PCCs originate from the adrenal medulla.
- PGLs originate from extra-adrenal paraganglia. PGLs are further divided accordingly to clinical and biological behavior into:
- HN PGLs that originate from parasympathetic paraganglia and therefore lack catecholamine secretion (111). All parasympathetic PGLs are denoted HN to reflect the localization of a majority of cases. Still, HN PGL can arise from the parasympathetic ganglia in the anterior and middle mediastinum along the course of the vagus nerve.
- Sympathetic PGLs that originate from sympathetic paraganglia, have ubiquitous distribution from the skull base to the pelvic floor, and are biochemically positive (111). Approximately 85% arise below the diaphragm.
- Metastatic disease is classified by the presence of PPGLs in nonchromaffin organs, a distinction that can sometimes be difficult to make especially for tumors along the aorta. The term *benign PPGL* was abolished to highlight the fact that all PPGLs should be considered to have metastatic potential.

In 2017, AJCC published the first staging system for PPGL that takes into account tumor location, size of primary tumor, and hormone secretion (112, 113).

- TNM system, T, primary tumor size and location; N, lymph node metastases; and M, presence and location of distant metastases. Readers should be cautioned because this staging system does not define metastasis, and it excludes HN PGL.
- Stage grouping into stage I to IV.

Proposed

In addition to the current WHO and AJCC classification systems, we suggest the following clinical attributes to contribute to a precision medicine decision-making process in the diagnosis and treatment of patients with PPGL (Table 3, Fig. 3).

Biochemistry

Elevated metanephrine, normetanephrine, and 3methoxytyramine contribute to the diagnosis of PPGL. In addition, the spectrum of catecholamines are inherently linked to paraganglial cell differentiation and metastatic potential and may be used as prognostic markers (86, 96, 107, 114).

Genetic syndromes

Guidelines from the US Endocrine Society and the European Society of Endocrinology recommend that

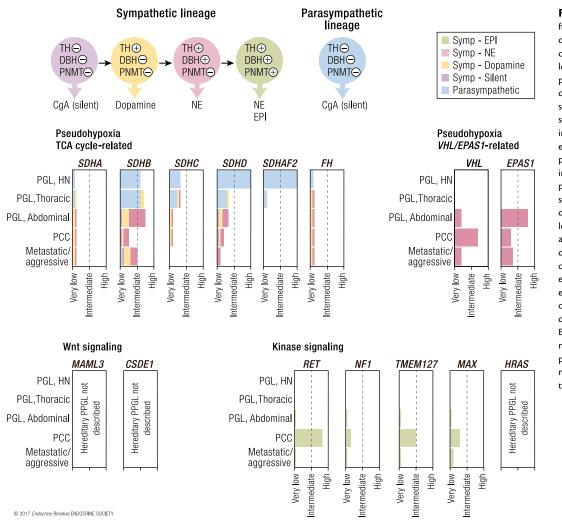

Figure 2. Approximate frequency of PPGL in different heritable contexts, according to localization and hormone profile. Upper left shows different differentiation stages indicated by color of sympathetic PPGL, including expressed enzymes and hormone production. Bar diagrams indicate frequency of parasympathetic and sympathetic PGLs at different anatomic locations as well as PCC and metastatic disease in different mutational contexts. +, enzyme expression, -, no enzyme expression; CgA, chromogranin A; DBH, dopamine β hydroxylase; EPI, epinephrine; NE, norepinephrine: PNMT. phenylethanolamine Nmethyltransferase; TH, tyrosine hydroxylase.

"all patients should be engaged in shared decision making for genetic testing" and "considered for genetic testing," respectively (1, 115). Because of the high degree of heritability and the ever-increasing influence on both diagnostic and therapeutic algorithms, we propose that now is the time for a universal recommendation of genetic in patients with PPGL (2, 3). Diagnosis of genetic syndromes can be made based on clinical criteria (that may be confirmed by genetic testing) or by genetic data alone:

- Clinical or genetic criteria: VHL syndrome, MEN2, NF1, FH
- Genetic criteria: SDHx, EPAS1, TMEM127, MAX

In a strive for clarity, we recognize the possibility of using a gene-based classification to better recognize the genetic syndromes that were characterized in this millennium: *SDHx*, *TMEM127*, and *MAX*. For genetic diagnostic procedures, we refer to this recent consensus statement (116).

Radiopharmaceutical

Functional imaging may aid in the diagnosis and staging of PPGL. A wide range of functional imaging approaches may be used for localization and staging. Somatostatin analog and MIBG uptake are also predictive factors for targeted internal radiation therapy that can be relevant in the case of progressive metastatic or unresectable disease.

Pathology

Generally, there is no established grading system in PPGL. We argue that the best future approach may be a combined clinical-biochemical-pathological approach.

Follow-up

Follow-up is needed to detect new events, (metachronous or recurrent PPGLs). All patients should be offered surveillance after PPGL resection. Follow-up for new events is recommended in carriers of germline mutations in PPGL susceptibility genes.

Table 2. PPGL Driver Genes and Genetic Syndromes

Gene	Proposed Syndrome Title	Current Syndrome Title	Transmission	Penetrance HN PGL	Penetrance Sympathetic PGL	Penetrance PCC	Mutation Variable Penetrance	Diagnosis	Other Manifestations
SDHA	Familial PPGL SDHA-related	Familial PGL type 5	AD	Very low	Very low	Very low	No	Genetic	GIST, pituitary tumors, pulmonary
SDHB	Familial PPGL SDHB-related	Familial PGL type 4	AD	Intermediate	Intermediate	Low	No	Genetic	chondroma, and RCC.
SDHC ^a	Familial PPGL SDHC-related	Familial PGL type 3	AD	Low	Low	Low	No	Genetic	
SDHD	Familial PPGL SDHD-related	Familial PGL type 1	AD, paternal	High (multifocal)	Low	Low	No	Genetic	
SDHAF2	Familial PPGL SDHAF2-related	Familial PGL type 2	AD	High (multifocal)	Very low	Very low	No	Genetic	
FH	Hereditary leiomyomatosis and renal cell cancer ^b		AD	Unknown	Unknown	Unknown	No	Clinical or genetic	Leiomyomatosis, RCC
VHL	von Hippel-Lindau syndrome		AD	Very low	Low	High (bilateral) ^c	Yes	Clinical or genetic	Hemangioblastoma, RCC, epididymal cystadenoma, pancreatic neuroendocrine tumors, retinal abnormalities
EPAS1	PPGL–somatostatinoma– polycythemia syndrome (Pacak-Zhuang syndrome)		Unknown (postzygotic)	Very low	High (multifocal)	High	Yes	Clinical or genetic	Polycythemia, somatostatinoma, retinal abnormalities, organ cysts
CSDE1	No predisposition to PPGL (only somatic mutations reported)								
MAML3	No predisposition to PPGL (only somatic mutations reported)								
RET	Multiple endocrine neoplasia type 2		AD	Very low	Very low	High (bilateral) ^d	Yes	Clinical or genetic	MEN2A: Medullary thyroid carcinoma, parathyroid adenoma. MEN2B; medullary thyroid carcinoma, mucosal neuromas, dysmorphic features.
NF1	Neurofibromatosis type 1		AD	Very low	Very low	Low (bilateral)	No	Clinical or genetic	Café-au-lait spots, Lisch nodules in the eye, neurofibromas, intellectual disability, dysmorphic features, skeletal abnormalities
MAX	Familial PPGL, MAX-related	Familial PCC	AD	Unknown	Unknown	Unknown	No	Genetic	Renal oncocytoma
TMEM127	Familial PPGL, TMEM127-related	Familial PCC	AD	Very low	Low	Intermediate	No	Genetic	
HRAS ^e	No predisposition to PPGL (only somatic mutations reported)								

Patients with familial PPGL related to SDHA-SDHD may present with Carney Stratakis syndrome (PGL and GIST) or Carney triad (PGL, GIST and pulmonary chondroma). Abbreviations: AD, autosomal dominant; GIST, gastrointestinal stromal tumor; MEN2, multiple endocrine neoplasia type 2; RCC, renal cell carcinoma.

^{*}PPGI. not included in clinical criteria.

[•]High in VHL type 2, low in VHL type 1.

^dGenotype dependent, 50% in cysteine mutations, low in noncysteine sites.

^CConstitutional mutations in *HRAS* codons 12, and rarely 13, cause Costello syndrome. To our knowledge no cases of PPGL and germline *HRAS* mutation have been described in the literature. It should be noted that somatic *HRAS* mutations in PPGL are restricted to codon 61 and rarely codon 13.

Targeted Diagnostics and Therapy in Hereditary PPGL

Precision medicine strives to improve patient care by using the unique clinical and molecular genetic profile of each patient and his or her disease (117). Here, we provide a current update on precision medicine in hereditary PPGL, structured according to interpretation of biochemical results; genetic syndromes, focusing on characteristics and classification; selection of the optimal imaging technique; histopathological classification; and choice of the ideal treatment option.

We must caution clinicians and patients of the current limitations of this concept for PPGL treatment selection. This initiative is still in its early phases and is supported only by limited evidence.

Interpreting biochemical results: novel applications for old biomarkers in hereditary PPGL

Contemporary data conclude that the spectrum of catecholamine secretion reflects paraganglial cell differentiation and can be used as a prognostic biomarker. There are at least four principal secretory profiles: adrenergic, noradrenergic, dopaminergic, and silent (Fig. 3, Tables 3 and 4). Chromogranin A is also a useful biomarker, especially in silent PPGLs (118, 119). Therefore, optimal screening and follow-up should include a quartet of biomarkers consisting of metanephrine, normetanephrine, 3-methoxytyramine, and chromogranin A, as discussed below.

Quantifying excess secretion of metanephrine, normetanephrine, and 3-methoxytyramine in either plasma

Table 3. Current, Proposed, and Future PPGL Classification Systems

Classification System	Criteria		Information	
WHO, current (2017)	Location, hormone production	PCC, adrenal	Diagnostic, prognostic, predictive	
		PGL, sympathetic		
		PGL, HN		
		Metastatic, PPGL in nonparaganglial tissue		
AJCC staging, current (2017)	Primary tumor size, primary tumor location, regional lymph node, or	T1, PCC <5 cm; T2, PCC ≥5 cm or sympathetic PGL; T3, invasion into surrounding tissues	Prognostic	
	distant metastases	N0/N1, absence or presence of regional lymph node metastasis		
		M0/M1, absence or presence of distant metastasis; further subgrouped based on location		
Biochemistry, proposed	Hormone production	Sympathetic	Diagnostic, prognostic	
		Silent		
		3MT, pos/neg		
		NMN, pos/neg		
		MN, pos/neg		
		Parasympathetic		
		3MT, pos/neg		
		NMN, pos/neg		
		Silent		
		3MT, pos/neg		
		NMN, pos/neg		
Genetic syndromes, proposed	Genetics, germline DNA	SDHx, FH, VHL, EPAS1, RET, NF1, TMEM127, MAX	Diagnostic, prognostic, predictive	
Radiopharmaceutical, proposed	Quantitative imaging parameters	⁶⁸ Ga-DOTATATE PET/CT, ¹²³ I-MIBG scintigraphy	Diagnostic, predictive	
Pathology, future potential,	Transcriptome, methylome,	Pseudohypoxia, TCA cycle–related	Prognostic, predictive	
	miRNAome, driver mutation	Pseudohypoxia, VHL/EPAS1-related		
		Wnt signaling		
		Kinase signaling		
Pathology, future potential	Germline + somatic mutations in driver genes	SDHx, FH, MDH2, VHL, EPAS1, EGLN1-2, CSDE1, MAML3, RET, NF1, TMEM127, MAX, HRAS, KIF1B, MET, FGFR1	Prognostic, predictive	
	Somatic mutations in modifier genes	ATRX, SETD2, TPS3, TERT, MKT2D		
	Histopathology and molecular pathology	Morphology, histology, cell proliferation, MGMT methylation, somatic mutation load		

For each factor, we described the criteria and how the information may be used to determine the clinical scenario. Diagnostic, detects or confirms presence of disease; prognostic, indicates the likely outcome from interventions. TCA cycle–related include SDHx (SDHA-SDHD, SDHAF2), FH and MDH2. Abbreviations: 3MT, 3-methoxytyramine; MN, metanephrine; NMN, normetanephrine; pos/neg, above reference limit.

or urine, is the diagnostic gold standard and should always be the starting point in screening or follow-up of patients with PPGL (120-123). Metanephrine or normetanephrine values three to four times above the upper reference limit are typically pathognomonic for PPGL, and a longitudinal comparison can be used to reflect relative tumor volumes. Tumor biochemistry mirrors PPGL biology and could be important for PPGL classification (114).

Through the pioneering work of G. Eisenhofer and others, we currently view the PPGL catecholaminergic spectrum as an indirect measurement of paraganglial cell differentiation regulated by HIF and MYC/MAXrelated signaling (96, 98, 124-126). Under normal conditions in the adrenal medulla, epinephrine is converted from norepinephrine in the final stage of catecholamine biosynthesis (127, 128). However, pseudohypoxic PPGLs always lack the necessary enzyme PNMT. Thus, these tumors are strictly noradrenergic and can be diagnosed preferentially by normetanephrine levels (86, 129). Furthermore, pseudohypoxic TCA cycle-related PPGLs have reduced synthesis or secretion of normetanephrine. Therefore, before a patient presents with signs and symptoms of catecholamine excess, most TCA cycle-related PPGLs have generally reached a larger size. Tumors $>_3$ cm in diameter (smaller size applies to TCA cycle-related PPGLs) possess an independent risk for metastasis (130). Thus, silent growth may cause delayed diagnosis, which could be one reason why pseudohypoxic TCA cycle-related PPGLs more often present with metastasis (22, 130). However, the low catecholamine content results in lower plasma concentrations, with mild or no peripheral adrenoceptor stimulation. This leaves the patient relatively "unharmed" from hormone-related morbidities, especially concerning the cardiovascular system, as described earlier (97).

The penultimate step in the catecholamine synthesis is the conversion of dopamine to norepinephrine (131). Up to 70% of *SDHx* carriers show reduced activity of the necessary catalytic enzyme dopamine- β -hydroxylase. They present with elevated dopamine (or its metabolite 3-methoxytyramine), most often in conjunction with elevated normetanephrine (99, 132, 133). Although dopamine results in negligible clinical symptoms, it represents another step down the paraganglial differentiation ladder and is associated with a negative outcome (114). Up to 70% of PGLs with elevated metoxytyramine have metastatic disease (124, 134).

Finally, and in contrast to most PPGLs, a small portion of those with TCA cycle–related sympathetic PPGLs also lack the starting and rate-limiting enzyme in catecholamine synthesis (tyrosine hydroxylase) and are therefore biochemically silent (109, 124). Unless tumor growth causes a mass effect, early detection of these cases remains a challenge. A potential solution could come from chromogranin A, which was shown to have a 22% increase in diagnostic yield compared with normetanephrine alone (118). Ultimately, the relative benefit of chromogranin A and metanephrines as well as anatomic imaging must be clarified in future studies.

In conclusion, pseudohypoxic TCA cycle–related PPGLs cause fewer catecholamine-related symptoms than other subgroups of PPGL, grow larger, reach more advanced stages, and metastasize more frequently, often before patients and their physicians are aware and able to perform the necessary investigations (125).

Genetic syndromes, focusing on characteristics and classification

Pseudohypoxia, TCA cycle-related

Mutations in SDHx cause autosomal dominantly inherited cancer syndromes with indistinct clinical presentations in between patients: HN PGL, sympathetic PGL, PCC, gastrointestinal stromal tumor (GIST), pituitary adenomas, and renal cell carcinoma, all with variable penetrance across the different syndromes (Table 2). The current Online Mendelian Inheritance in Man (OMIM) classification recognizes familial PGL types 1 to 5, which were consecutively assigned to SDHA-D and SDHAF2, following their chronological order of discovery. These syndromes lack clinical criteria and are diagnosed based on the genetic findings. In an attempt to clarify the nomenclature, we propose using a gene-related description (Table 2). In addition, Carney triad (GIST, extra-adrenal PGL, and pulmonary chondroma) and Carney-Stratakis syndrome (GIST and PGL) are two clinical syndromes in which a proportion of patients are related to mutations in SDHx (135-137). Recently, postzygotic epigenetic SDHC mutations were identified in patients with Carney triad; the significance of this finding for clinical practice remains to be established (138, 139).

Familial PPGL, *SDHA*-related (OMIM nomenclature familial PGL type 5), is thought to be an autosomal-dominant syndrome associated with PCC and sympathetic and parasympathetic PGLs. Among 70 patients having PPGL in the context of *SDHA* mutation there were 9 cases (13%) with metastatic disease (140, 141). At the National Institutes of Health (NIH), five out of seven *SDHA*-mutated PPGLs had metastatic disease (K. Pacak, unpublished observations). However, PPGL penetrance of *SDHA* mutation is estimated to be low; there is not a single known family with more than one individual affected by disease, and index patients rarely develop multiple tumors (44, 140–143).

Familial PPGL, *SDHB*-related (OMIM nomenclature familial PGL type 4), is an autosomaldominant syndrome (45) that was initially thought to have almost complete penetrance but has now been adjusted to about 25% to 50% (16, 144–150). A metaanalysis found that metastatic disease occurs in 17% of patients (95% CI, 10% to 28%) (40). The mean age of diagnosis of the first PPGL is typically in the third or fourth decade (145). Penetrance in pediatric patients is low, but the precise risk is disputed, and disease may occur as early as 3 years of age (16, 144–146). Among the patients who had PPGL manifestation before 18 years of age, 25% and 12% developed a second and third PPGL, respectively (mean follow-up

Figure 3. Current synthesis of the important clinical facts that contribute to the decision-making process in diagnosis, follow-up, and treatment of PPGL.

Classifications

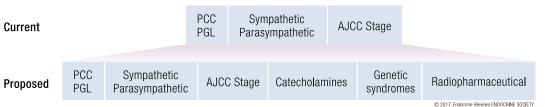

of 10 years) (29). Presentation of metastatic disease occurs both at diagnosis and at metachronous time points, with the mean time to metastasis being 8 years (range 0 to 25) (12).

Familial PPGL, *SDHC*-related (OMIM nomenclature familial PGL type 3), is a rare autosomaldominant syndrome that manifests mainly with parasympathetic PGLs. Development of metastatic disease is uncommon, and only 25% of patients have multiple tumors (151–153).

Familial PPGL, SDHD-related (OMIM nomenclature familial PGL type 1), is an autosomal-dominant syndrome with paternal transmission (47). The most prominent feature in SDHD carriers is the HN PGL, which has an almost complete penetrance and normally presents after the patient is 30 years old (16, 144, 145). The penetrance of PCC and sympathetic PGLs is ~50% and ~30%, respectively (16, 144, 145). A metaanalysis found that the risk of metastatic disease in SDHD-related PPGLs was ~8% (95% CI, 2% to 26%) (40). Only considering the pediatric population, the mean age of diagnosis is ~14 years; however, PPGLs may occur as early as 5 years of age (29). Sixty percent of pediatric patients with SDHD with disease manifestations developed a second PPGL, and 25% of patients developed a third (mean follow-up 13 years) (20).

Familial PPGL, *SDHAF2*-related (OMIM nomenclature familial PGL type 2), is an autosomaldominant syndrome that has been detected only in a few European families and shows almost complete penetrance for parasympathetic PGLs (48, 154–156). Most patients have multifocal HN PGLs, and there are no reported cases of metastatic disease.

Germline *FH* mutations were previously known to occur in the context of hereditary leiomyomatosis and renal cell cancer (157). Recent reports have shown germline *FH* mutations in a few patients with PPGLs (20, 21, 49). Occurrence of PPGL was later assessed in 182 carriers with *FH* mutations, identifying 2 cases (1%) of PCC (158). The phenotype of the affected patients was characterized by multifocal PPGLs and a high frequency of metastatic disease (20, 21, 49).

Pseudohypoxia, VHL/EPAS1-related

The VHL syndrome is inherited in an autosomaldominant fashion and can be diagnosed with clinical or genetic criteria. The overall penetrance of PPGLs in VHL syndrome has been estimated at \sim 30% (159). However, clear genotype–phenotype correlations exist, and alleles with a high risk of PPGL are well documented and subgrouped into VHL type 2 (reviewed in ref. 160).

PPGL-somatostatinoma-polycythemia syndrome (Pacak-Zhuang syndrome) almost exclusively occurs in carriers with somatic mosaicism; only one carrier with a germline mutation (presenting without somatostatinoma) has been described in the literature (55, 161). The mosaic status of the mutation can be confirmed through analysis of leukocytes or buccal swab by using special genomic analyses, capable of detecting low allele frequencies (162). The largest report describes seven patients, and the remaining manuscripts are confined to case presentations (162, 163). Patients harboring the pathogenic allele without disease manifestations have not been identified. Interestingly, all PGLs in these patients are multiple and recurrent, and about 30% present with metastatic disease (163).

Kinase signaling

MEN₂ is inherited in an autosomal-dominant fashion and diagnosed with clinical or genetic criteria. Penetrance of PCC in MEN₂ is dependent on genotype; variants in the *RET* cysteine-rich extracellular domains (exons 10 to 11) or in codon 918 constitute a majority of MEN₂ cases and have a penetrance of ~50%, whereas only a few percent of the noncysteine carriers develop PCC (164, 165).

Familial PPGL, *TMEM127*-related, is caused by germline mutations in *TMEM127*, which has an autosomal-dominant inheritance of PCC. Penetrance was estimated at 32% from a six-generation family tree with 151 individuals (166). PCCs are bilateral in one-third of patients with disease manifestation (140, 167).

Familial PPGL, MAX-related, is caused by MAX mutations and has an autosomal-dominant PPGL inheritance that has a particular predisposition for PCC, and ~50% of patients present with bilateral tumors (69, 140).

Up-to-date imaging approach imaging approach to localization and staging of hereditary PPGLs

It is known that PPGL mutation status may guide the selection of the most appropriate tracer in functional

Table 4.	Biochemical	and	Imaging	Approach	to PPGL
----------	-------------	-----	---------	----------	---------

Cluster	Gene	Biochemistry	Functional Imaging	Near Future Developments
Pseudohypoxic, TCA cycle–related	SDHA SDHB SDHC SDHD SDHAF2	Norepinephrine/normetanephrine, 3-methoxytyramine chromogranin A	⁶⁸ Ga-DOTATATE PET/CT	Metabolite profiling, MR spectroscopy
	FH			
Pseudohypoxic VHL/EPAS1-related	VHL-related	Norepinephrine/normetanephrine	VHL-related should have similar imaging as EPAS 1 related = 18F-DOPA PET/CT	Hypoxia imaging
	EPAS1-related		¹⁸ F-DOPA PET/CT (EPAS1)	
Wnt signaling	CSDE1	Norepinephrine/normetanephrine,	Optimal tracer unknown	
	MAML3	epinephrine/metanephrine		
Kinase signaling	RET NF1 MAX	Norepinephrine/normetanephrine, epinephrine/metanephrine	¹⁸ F-DOPA PET/CT	
	TMEM127			
	HRAS			

Abbreviations: DOPA, dihydroxyphenylalanine; FDG, fluorodeoxyglucose.

imaging (reviewed in ref. 168). In the last year, the role of SSTR imaging for improved localization and staging was confirmed in metastatic TCA cycle–related PPGLs and in HN PGLs, regardless of their genetic background. In three prospective trials, we were able to demonstrate the superior lesion detection rates of ⁶⁸Ga-DOTATATE PET/CT when compared with other radiopharmaceuticals (90–92). For pseudohypoxic *EPAS1*-related PPGLs, we have recently showed the superior performance of ¹⁸F-FDOPA PET/CT (163, 169).

In the localization of PPGLs, anatomic imaging has almost 100% sensitivity for adrenal chromaffin tumors (170, 171). However, it has less accuracy in more complex disease scenarios, including small or multiple PCC, PGLs, recurrent, and metastatic disease (90, 170). As researchers investigated more accurate techniques, they unconsciously exploited the inherently high glucose turnover in pseudohypoxic PPGLs (103, 104). A proof of principle of ¹⁸F-FDG PET/CT in PPGL was published in 1993, followed by independent confirmatory results (105, 172). Nearly 20 years later, Timmers et al. presented a comparative study of 139 PPGLs that "dethroned" traditional imaging by demonstrating superior detection of metastatic lesions by ¹⁸F-FDG PET/CT compared with both CT/ magnetic resonance imaging (MRI) and ¹²³I-MIBG single-photon emission computed tomography (SPECT) (173). For SDHx-mutated PPGLs, the performance of ¹⁸F-FDG PET/CT turned out to be a game changer, with 100% and 92% (95% CI, 87% to 97%) detection rates for primary and metastatic tumors, respectively (173). This

led to the 2014 recommendation by the US Endocrine Society Task Force for Pheochromocytoma, which stated that ¹⁸F-FDG PET/CT should be used for assessment of metastatic PPGLs (1).

Compared with other neuroendocrine tumors, imaging that targeted SSTRs was initially deemed inferior in PPGLs (94). Once more, pseudohypoxic TCA cycle-related PPGLs were shown to be unique, having a high expression of SSTR type 2 (SSTR2) that was translated into optimistic results on somatostatin receptor functional imaging (87, 174, 175). When evaluated at the NIH, the first study showed that ⁶⁸Ga-DOTATATE PET/CT had an almost perfect lesion detection rate, 98.6% (95% CI, 96.5% to 99.5%), which was superior to ¹⁸F-FDG PET/CT (90). The second NIH study with HN PGLs revealed a 100% detection rate of ⁶⁸Ga-DOTATATE PET/CT compared with 71% of ¹⁸F-FDG PET/CT (91). Our experience is that ⁶⁸Ga-DOTATATE PET/CT provides excellent and precise diagnostic localization, especially for metastatic SDHB-related PPGL.

Based on these experiences, we recommend ⁶⁸Ga-DOTATATE PET/CT for localization and staging of PPGL in patients with *SDHx* mutations. ⁶⁸Ga-DOTATATE PET/CT is now approved by the US Food and Drug Administration for localization of neuroendocrine tumors expressing SSTRs. At the NIH, we have extended the use of ⁶⁸Ga-DOTATATE PET/CT to pediatric patients with PPGL. Our preliminary results show that 68Ga-DOTATATE have a lower sensitivity for abdominal PGLs in this setting (K.P., unpublished observations).

REVIEW

Another decisive advantage of ⁶⁸Ga-DOTATATE PET/CT is its predictive power for efficacy of peptide receptor radionuclide therapy (PRRT) with 177 Lu-DOTATATE, which could expand the scope of theranostics based on ⁶⁸Ga/ ¹⁷⁷Lu-labeled DOTATATE for patients with PPGL (176-178). In the NETTER-1 trial, ¹⁷⁷Lu-DOTATATE was the first therapeutic intervention to demonstrate improved survival with high evidence in small intestinal neuroendocrine tumors (179). Results on long-term safety of 177Lu-labeled DOTATATE were recently published for gastroenteropancreatic and bronchial neuroendocrine tumors; among 610 patients, acute leukemia occurred in 4 (0.7%) and myelodysplastic syndrome in 9 patients (1.5%), similar to previous studies (180, 181). Grade 3 to 4 nephrologic and hematologic toxicity occurred in 2 out of 872 (0.2%) and 70 out of 872 (8%) (180, 181). As the data from the NETTER-1 (179) mature, we will have a better idea of the summarized benefit from this therapy in neuroendocrine tumors.

Molecular pathology: closing in on a grading system?

The inability of pathology grading to identify metastatic PPGLs and a lack of prognostic factors that can exclude recurrence are two major problems in the care of patients with PPGLs. At present, each clinician must summarize information from tumor location, biochemistry, and size as well as patient age and genetic syndrome to make his or her own risk prediction. A meta-analysis showed that PGLs have a strong tendency for recurrence compared with PCCs (hazard ratios of 8.8 and 11) (182-184). Syndromic disease was the second strongest factor for recurrence compared with sporadic tumors (hazard ratios of 3.4 and 14) (182-184). Larger tumor size (hazard ratio 1.2 for each additional centimeter in tumor diameter) was also a risk factor (182, 184). However, the studies underlying this meta-analysis were performed at a time when the knowledge of the genetic background was limited. Indeed, SDHB mutation status is the strongest risk factor for metastatic disease (12, 28, 185).

Several pathology-based classification systems have been proposed. Thompson et al. described the first pathology scoring system, PCC of Adrenal Gland Scaled Score (PASS), to identify metastatic PPGL (186). However, because validation of PASS showed inconsistent results, Kimura et al. proposed the grading system for adrenal PCC and PGL (GAPP). GAPP is a clinical-biochemical-pathological grading system that separates PPGL into well-differentiated (WD), moderately differentiated (MD), and poorly differentiated (PD) (187) cases. These categories show different frequencies of metastatic disease; 4% (WD), 60% (MD), and 82% (PD), as well as different frequencies of 5-year survival 100% (WD), 67% (MD), and 22% (PD) (187). One potential refinement of GAPP could be to include measurements of *O*-methylated metabolites (188). As previously mentioned, data from the TCGA and other studies also suggested that tumor mutation status could be used to identify aggressive disease (3, 77). We acknowledge the potential of biochemistry and digital–molecular pathology to further refine GAPP, which could help stratify patients into groups that may benefit from different follow-up approaches.

Treatment of hereditary and sporadic PPGL

An overview with recommendations for treatment of patients with PPGL is provided in Table 5. For all patients with elevated norepinephrine or metanephrine the present-day recommendation is to offer preoperative pharmaceutical "blockade" regardless of symptoms (188–191). There has been no randomized trial for pharmaceutical blockade in the palliative situation. However, because of the limited toxicity of these agents and the potentially disastrous consequences of catecholamine secretion (31, 38, 192), it is our strong recommendation that patients in this scenario should be offered such pharmaceutical treatment (1). In the palliative scenario, such treatment has to be balanced with side effects to avoid worsening quality of life (1).

The most common regimen is alpha-adrenoceptor blockade with appropriate titrations that allow for safe surgical and medical interventions. Preoperative blockade can also be different in various hereditary tumors, and those with pseudohypoxic PPGL often need alpha-adrenoceptor blockade and less commonly addition of beta-adrenoceptor blockade. For those in the kinase signaling cluster, beta-adrenoceptor blockade are often used because of high epinephrine levels that stimulate cardiac beta-adrenoceptors, resulting in tachyarrhythmia.

Surgery has always been, and will continue to be, the preferred therapy for localized, sympathetic PPGLs (193, 194). Deciding on treatment of parasympathetic PPGLs is more delicate. There is less benefit from a curative surgical approach, which must be balanced against potentially adverse treatment-related morbidities, especially of the cranial nerves in vagal and jugular PGLs (195). However, particularly *SDHB*related HN PGLs are associated with a higher risk of metastatic disease, and it can be discussed whether they should be offered more aggressive surgical approach. In cases where surgery is considered a high risk, therapeutic radiation (radiotherapy, radiosurgery) can be a less invasive venue that still offer curative-like outcomes (196, 197).

Palliative treatment should be offered to alleviate hormonal symptoms or delay tumor progression, but it must take into account the intrapatient and interpatient heterogeneity in tumor behavior. The median time to progression in therapy-naive patients with PPGL, regardless of mutation, was reported by Hescot *et al.* at 13.5 months, and almost 20% had ongoing stable disease "All patients with PPGL are at risk for tumor recurrence even after complete resection without residual disease."

Table 5. Treatment Manual for PPGL

	Scenario	Intervention	Ref	#
Staging and blockade	Elevated plasma or urine normetanephrine and/or metanephrine	a. alpha-adrenoceptor blocker, eg, doxazosin 1−2 mg, increase 2−4 mg weekly to maximum tolerated dosage for ≤30 mg/d.		1.1
		b. Localization studies CT, MRI, or PET/CT.	(168)	1.2
Localized stage	Thoracic or abdominal/pelvic	Curative resection, if safe.	(1)	2.1
	HN	Surgery, external beam radiation, locoregional therapy, or watchful waiting. If not possible, follow algorithm for malignant disease 5.3.1.	(41)	2.2
Metastatic stage	Elevated plasma or urine normetanephrine and/or metanephrine	a. Palliative doxazosin 1–2 mg, increase 2–4 mg weekly. Balance maximum tolerated dosage to quality of life.	(191)	3.1.1
		b. Before start of any treatment, doxazosin according to 1.1.		3.1.2
	Confined disease	Surgery, external radiation, or locoregional therapy if safe and with acceptable morbidity. If not, proceed to 3.3.1.		3.2
	Disseminated disease	Medical treatment to alleviate hormone or mass effect alternatively at disease progression. Perform ¹²³ I-MIBG scintigraphy and ⁶⁸ Ga-DOTATATE PET/CT.		3.3
	First-line ¹³¹ I-MIBG or ⁶⁸ Ga-DOTATATE	123 I-MIBG = 68 Ga-DOTATATE, choose 131 I-MIBG.		3.4.1
	positive ^a	$^{123}\mbox{l-MIBG} > {}^{68}\mbox{Ga-DOTATATE, choose} {}^{131}\mbox{l-MIBG}.$		3.4.2
		123 l-MIGB $<$ 68 Ga-DOTATATE, choose 177 Lu-DOTATATE.		3.4.3
	Second-line or first-line ¹²³ I-MIBG/ ⁶⁸ Ga-	Priority I. Rechallenge ¹²³ I-MIBG or ⁶⁸ Ga-DOTATATE.		3.5.1
	DOTATATE negative	Priority II. CVD, ^a if WHO performance status >1 or wish for nonhospitalization, proceed to 3.5.3.		3.5.2
		Priority III. Temozolomide, Tyrosine kinase inhibitor or experimental therapy.	(213, 214)	3.5.3

[°]CVD chemotherapy may be considered as first-line therapy in patients where the investigator considers the disease as rapidly progressing; recommendations are based on own experience with PPGL.

at 4 years (198). Based on our own experience and recent data from Hamidi *et al.*, a subset of patients with rapidly growing PPGLs experience a very short median time to progression (199); additional longitudinal observation studies are needed to facilitate a new grading system to distinguish indolent tumors from those in need of early therapy, because of their aggressive behavior. It has not been defined at what time point patients with metastatic PPGL benefit most from systemic therapy. In such a scenario without proper evidence, we believe that a multidisciplinary discussion may facilitate a better balancing act between treatment efficacy and side effects.

Surgery can be used in selected patients to reduce tumor volume and catecholamine burden, with subsequent improvements in blood pressure control (200).

Currently, ¹³¹I-MIBG is the most studied treatment in metastatic PPGL and has been investigated in small prospective trials (201–203). We recommend that it be used as a first-line treatment in patients who are positive on ¹²³I-MIBG scintigraphy and have slowly growing metastatic lesions. A new preparation of ¹³¹I-MIBG, produced on the Ultratrace* platform,

Crona et al

may increase tumor uptake and treatment efficacy (204). It is being evaluated in a phase II trial (NCT00874614) that reported a preliminary radiological partial response rate of 35% (n = 34), comparable with standard ¹³¹I-MIBG treatment (205). High-dose ¹³¹I-MIBG is associated with hematologic side effects. The spectrum of side effects on the Ultratrace' platform has yet to be presented. The effects of radiolabeled somatostatin analogs have also been demonstrated in small retrospective studies (206-209). Chemotherapy with cyclophosphamide, vincristine, and dacarbazine (CVD) remains the second most studied palliative approach and is especially used in patients who present with rapidly progressing metastatic disease (210, 211). CVD is effective in metastatic SDHB-related PPGL, a finding that was confirmed by our own retrospective data (212). Anecdotal reports have suggested several other treatment approaches, a few of which deserve further evaluation. First, monotherapy with the alkylating agent temozolomide showed a 50% partial response rate in SDHB carriers (n = 10) in a retrospective series (213). A second, retrospective study of the tyrosine kinase inhibitor sunitinib also showed three partial responses and five stable diseases (total n = 14) (214). In six hereditary PPGLs belonging to the pseudohypoxic cluster, there were one partial response, four stable, and one progressive disease (214). Sunitinib is being investigated in the first prospective, randomized, placebo-controlled trial in PPGL (FIRSTMAPPP, NCT01371201). This study demonstrated to the scientific community that large, international trials are feasible in this patient population. A second tyrosine kinase inhibitor, pazopanib, was prospectively investigated in six patients; one of the six had a partial response (215). Tyrosine kinase inhibitors axitinib (NCT01967576) and cabozantinib (NCT02302833) are also being evaluated in single-arm phase II studies.

Follow-up

All patients with PPGL are at risk for tumor recurrence even after complete resection without residual disease, and the current WHO classification stresses that all PPGLs have a metastatic potential (110, 115). Those with a genetic predisposition are also at risk for developing new PPGLs (4). Surveillance is used with the intention to improve survival and reduce suffering by early identification of new PPGL events. It is thought that reduced time to diagnosis could result in an increased chance of curative therapy and reduced exposure to pathological levels of catecholamines. These notions are supported by limited scientific evidence. Clinical execution is made even more difficult by the pronounced interpatient heterogeneity, providing a strong rationale to offer personalized surveillance programs (1). To determine the risk of a new PPGL event, we propose using genetic mutation together with disease characteristics (Fig. 4). Characteristics of the individual patient and within families also have to be considered. Patients with presentation of disease at a young age have a high risk of new PPGL events, especially in carriers of mutations belonging to the pseudohypoxic subgroup (29). Taking these complexities together, it is inevitable that the cultural context will influence the surveillance practice. Management by multidisciplinary teams with experience from PPGL is highly encouraged (1).

Current recommendations are that all patients with PPGL should be offered postoperative surveillance (1, 115). The precision medicine approach suggests that sporadic PCCs without risk factors have a low risk of recurrence, and patients could be offered a less comprehensive follow-up program (115). Patients with sporadic PCC and available risk factors as well as all PGL should be offered lifelong surveillance (1, 115). At a minimum, such follow-up should include clinical examination and metanephrine measurements. The role of anatomical imaging remains to be defined, and we suggest that such practice is warranted only in patients considered to have a very high risk of recurrence.

Endocrine Society guidelines recommend that patients with hereditary PPGL should be offered a mutation-tailored surveillance program (1). Such recommendations for screening and follow-up have been published for VHL, MEN2, and NF1 (Table 6) (4, 160, 200, 216, 217). More recently, consensus statements on SDHx, TMEM127, and MAX syndromes became available (200, 218). As a general rule, all patients should have clinical examination, biochemistry testing, and anatomical imaging at screening. Those considered to have a low risk of new PPGL events may be offered a follow-up consisting of clinical examination or measurement of metanephrines as well as 3-methoxytyramine in relevant cases. Those with a higher risk should also be offered periodical anatomic imaging, especially TCA cycle-related PPGLs, which often have less biochemically active PPGLs (219). MRI is preferred to minimize radiation exposure. Whole-body examination with a diffusionweighted imaging protocol is proposed as a costeffective method with high sensitivity to detect both PPGL and other tumors related to relevant genetic syndromes (219). If PCC is suspected from patient symptoms or biochemistry, CT scans have the best performance for localization (1). Contrast-enhanced ultrasound has attracted interest, but there are insufficient data to recommend it for PPGL screening (200). The need to perform complementary radionuclide imaging and the choice of optimal radiopharmaceuticals should be tailored to individualized situations and decided by an experienced multidisciplinary team. Ultimately, large prospective studies are needed to adequately estimate the benefit from surveillance for new PPGL events in the various subtypes of patients.

Future Classifications and Tailored Therapies

The unique biology related to different PPGL mutations can thus be translated into improved diagnostic, imaging, and prognostic biomarkers. Although progress in treatment of PPGL has developed more slowly, the imminent pharmacological pipeline is indeed promising. Several drugs targeting a broad range of features unique to PPGL are in different developmental stages.

Genetic instability is the force driving a majority of cancers, and DNA is the ultimate target for chemotherapy and radiotherapy. An improved understanding of how cancer cells maintain their genome has enabled researchers to target features unique to cancer cells, using both established and novel drugs. These include chemotherapy, betaemitting radiotherapy, ataxia telangiectasia and PARP inhibitors, which are all context specific (220–222). Genes involved in chromatin maintenance include *ATRX*, *TP*53, and *SETD2*, all of **Figure 4.** Algorithm for personalized follow-up of pheochromocytoma and paraganglioma patients where risk from genetic subtype is added to disease characteristics (healthy carriers assigned zero risk) to estimate a PPGL risk score that incorporates risk of new PPGL events and frequency of metastatic disease. In addition, family history of metastatic PPGL and presentation at a young age may warrant increased surveillance of other members of that particular family, especially in patients with *SDHx*. Proposed definition of high-risk PCC: diameter >5 cm, 3–3.5 cm for *SDHB* carriers, young age at diagnosis, or moderately to poorly differentiated PPGL accordingly to GAPP classification system. Detailed description of surveillance, clinical; patient history and clinical investigation to cover symptoms of catecholamine secretion in addition to relevant information for the particular genetic syndrome. Metanephrines: selection of biochemical tests can be guided by mutation subtype as well as PPGL secretory profile of that particular patient. 3-methoxytyramine is recommended for SDHx patients only. Chromogranin A is optional. Imaging should include MRI or ultrasound of relevant anatomical sites; CT scan can be used too, based on MRI results, a radiologist's advice, or a physician's recommendation after detailed patient evaluation. R0, absence of residual PPGL after treatment. *, indicates high uncertainties in assumption of PPGL risk score.

PPGL surveillance algorithm

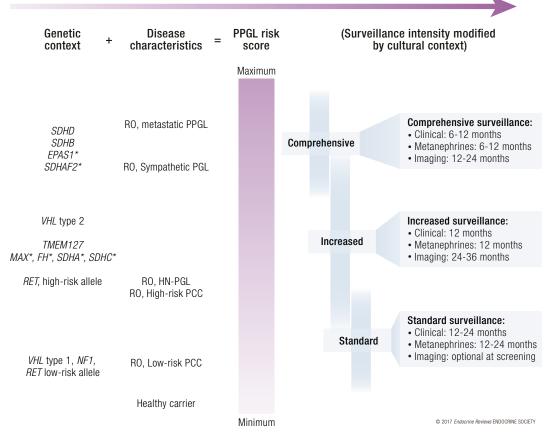

which have been identified with recurrent mutations in PPGL (3, 71, 72). The prognostic and predictive impact of these genes is currently being investigated.

Pseudohypoxic TCA cycle–related tumors harbor a unique methylome that is characterized by global hypermethylation, a discovery initially described by Letouzé *et al.* (49, 82). The demethylating agents azacytidine and decitabine are undergoing evaluation in *SDHx*-mutated gastrointestinal stromal tumors, and we expect that the NIH will open a trial investigating SGI-110 in *SDHx*-related tumors including PPGLs in 2017.

Another promising vulnerability in pseudohypoxic TCA cycle-related PPGL is its unique metabolome. Because succinate dehydrogenase-deficient cells rely on hijacking alternative metabolomics pathways to support their survival, they will become vulnerable to a pharmaceutical blockade, which in theory should leave healthy cells untouched (102). With the invention of MRI spectroscopy, metabolic effects of such interventions could possibly be followed *in vivo* and in real time (223, 224). A potential metabolic drug target includes glutamine synthesis. The glutaminase inhibitor CB-839 is undergoing phase I evaluation (NCT02071862) and will include succinate dehydrogenase–deficient tumors. This research exemplifies how basket trials, collecting rare tumors with shared molecular alterations, may facilitate more comprehensive trials.

Mechanisms underlying tumorigenesis in pseudohypoxic PPGLs converge on the HIF-signaling pathway, and several investigators are looking into how this hypoxiome may be exploited for therapeutics. Chemotherapy (225) and inhibition of vascular endothelial growth factor signaling, HIF-2 α (226), or the succinate receptor (227) all represent possible future avenues for a drugging the hypoxia signaling pathways. In addition to the ongoing prospective, randomized, placebo-controlled phase II trial of sunitinib (NCT01371201), a novel HIF-2 α inhibitor, PT2385, is being evaluated in an ongoing phase I trial (NCT02293980) in metastatic renal cell carcinoma. The relationship between inactivation of *VHL*, in both sporadic and syndromic cases, and outcome of treatment with tyrosine kinase inhibitors has shown contradictory findings; clarifying results from prospective phase II studies are awaited shortly (228, 229).

As already mentioned, PRRT with either 90Y- or ¹⁷⁷Lu-coupled somatostatin analogs can be guided to PPGL cells through their increased expression of SSTR2s (230). We expect that a prospective phase II trial of ¹⁷⁷Lu-DOTATATE in PPGL will open at the NIH in 2017. Further developments of this concept are also being investigated; SSTR2 antagonists may increase tumor uptake compared with normal tissues, and ²¹³Bi-DOTATOC, an alpha particle emitter, has a stronger source of radioactive energy and therefore has greater cytotoxic effect (231, 232). In addition to these receptor-targeted agents, other radiopharmaceuticals based on affinity for bone matrix can be used in patients who develop bone metastases. ²²³Radichloride has demonstrated effect in prostate carcinoma (233). Given the high incidence of metastatic bone disease that accumulates bone-seeking radiopharmaceuticals in PPGLs, this effect would allow the use of Ra-223 dichloride (an alpha particle emitter) in a subset of patients with a positive bone scans.

SSTR2s can also be targeted by long-acting somatostatin analogs that have shown long-term disease stabilization in closely related gastroenteropancreatic neuroendocrine tumors (234). Somatostatin analogs have few side effects (234). Recent data from animal models indicate that long-term treatment can stabilize endocrine neoplasms and increase survival in the related hereditary syndrome multiple endocrine neoplasia type 1 (235). Thus, a prospective phase II trial using the somatostatin analog lanreotide should be launched for metastatic PPGL. Deregulated cell signaling as a consequence of mutations in *RET* and *NF1* may render these cases sensitive to tyrosine kinase inhibitors (*RET*) or MEK inhibitors (*NF1*) and has shown promising results in other tumors, but it is still unknown whether these results may be extrapolated to PPGL (236, 237).

The publisher of Science magazine declared cancer immunotherapy the breakthrough of the year in 2013. This treatment modality has resulted in improved treatment of multiple cancers, including melanoma and lung cancer, that demonstrated unprecedented, durable responses (238, 239). It appears that cancers with high mutation loads are particularly susceptible to the immune system. One likely explanation is that more nonsynonymous and insertion deletion mutations will generate neoantigens that will make cancer cells different compared with normal cells and therefore visible to the immune system (240, 241). Although the genomes of PPGLs are relatively intact, the paraganglial cell is a specialized entity with a unique set of transcripts. This finding could have a potential use for increasing immune cell recognition, either through already-registered immune checkpoint inhibitors (CTLA4 and PD-1 antibodies) or newer approaches, such as vaccines, immune cells, or microbe-based therapies (242, 243). Intriguingly, there is a case report of a PPGL that responded to treatment with interferon (244).

Future role of precision medicine and targeted therapies in hereditary PPGL

The future pipeline for treatments of PPGLs looks promising. However, until appropriate data are available, it is recommended that experimental molecular profiling be used to guide clinical decision making within research protocols (245). Although it may be tempting to extrapolate experiences from other diseases, predictive factors and drug targets are strictly dependent on tissue context, well exemplified by the variable experiences from targeting *BRAF* V600 mutations in different tumors (246). Second, as a consequence of tumor evolution, biomarkers may not always occur in a ubiquitous manner (81, 247, 248). Thus, although rare cancers can benefit from learned experiences in other diseases, they should be used only to generate research hypotheses and not affect clinical care.

Author	On Behalf Of	Scenario	Reference
Lenders <i>et al.</i>	Endocrine Society	R0 PPGL	(1)
Plouin <i>et al</i> .	European Society of Endocrinology	R0 PPGL	(115)
Brandi <i>et al</i> .	International Consensus Group	RET	(217)
Rednam <i>et al.</i>	North American Consensus Group	VHL, SDHx, TMEM127, MAX	(200)
Nielsen <i>et al.</i>	International Consensus Group	VHL	(160)

Recommended in-depth reading for follow-up of patients with PPGL. Abbreviations: R0, absence of residual PPGL after treatment. Despite ongoing celebrations and hope with regard to precision medicine–related therapies, clinicians must be cautious about rushing into experimental or offlabel treatments, which could result in harming rather than healing the patient.

Propositions to maximize tumor response while minimizing toxicity must recognize the infinite possibilities of empirical tests. Future directions must focus on building mathematical models describing tumor growth during therapies and implementing modeling tools for the personalization of treatment schedules and sequencing. Predictive biomarkers of treatment responses, such and molecular imaging and circulating DNA (249), can also help physicians determine which patients will benefit the most from treatment (250). The response evaluation based on response evaluation criteria in solid tumors has many limitations, especially for monitoring response to targeted therapies and PRRT. PET imaging, as well as high-field and ultra-high-field MRI with the use of multiparametric image postprocessing and analysis, can provide reliable biomarkers of response to therapies. These imaging techniques must be evaluated in the setting of clinical trials in comparison with classic follow-up (251).

As we start to generate "big data" for each individual patient, transforming information in a resourceeffective manner to deliver evidence-based recommendations will be a major challenge. Here, artificial intelligence or machine learning has been recognized as a potential solution (250, 252) and may ultimately disrupt the way traditional health care is performed, by democratizing information and interpretations, shifting power from providers to the patients.

Over time, when more data and experience are available, we are optimistic that precision therapy may provide a path toward increased therapeutic efficacy in PPGL. Each patient could have his or her own

© 2017 Endocrine Reviews ENDOCRINE SOCIETY

Patient Disease Biochemical Genetic Radiopharma-Molecular characteristics stage spectrum syndrome ceutical pathology Algorithm Precision medicine card Staging: [variable tracer] PET/CT Screening: Metanephrines/3-methoxytyramine, chromogranin A Treatment: · Possibly MRI or CT [variable targeted region] Localized stage → surgery, external beam radiation, or locoregional therapy • Metastatic stage \rightarrow ¹²³I-MIBG scintigraphy Localization: and ⁶⁸Ga-DOTATATE PET/CT to predict success • MRI or CT, [variable tracer] PET/CT of therapeutic nuclear medicine. Chemotherapy with CVD or temozolomide. TKI **Disease** free PCC/PGL Management: Elevated metanephrines → "blockade" Management and follow up: • Localized \rightarrow complete resection, therapeutic Genetic screening from age [variable] nuclear medicine or watchful waiting No prior/current disease --> biochemistry Metastatic

palliative treatment for and/or anatomic imaging [variable] frequency alleviating hormone or mass effect, alternatively at disease progression Future precision oncology treatments **DNA** instability Methylomics Metabolomics Hypoxiomics Radiopeptides SSTR2 Immunomics Agonist, Topoisomerase 177Lu-DOTATATE, Azacytidine and Glutaminase HIF-2α Checkpoint antagonist or PARP inhibitors inhibitors 223Ra-Cl2 decitabine inhibitors (Octreotide/ inhibitors Lanreotide)

Figure 5. Schematic of a future precision medicine workflow. Top: Relevant factors for disease assessment. Middle: Recommendations presented on a precision medicine card based on whether the patient is disease free. Bottom: Future potential treatments for systemic disease. PARP, poly [ADPribose] polymerase; TKI; tyrosine kinase inhibitor.

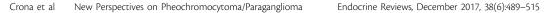

precision medicine card (physical or cloud based), which carries the information that is necessary to personalize his or her care (Fig. 5).

Disease Prevention: Transforming the Lives of Patients With Hereditary PPGL

Precision medicine is most commonly associated with diagnosis and treatment. However, insights from the underlying biology can also be used to design tailored interventions to completely avert disease: (primary) precision prevention. Current ideas on how such a preventive approach of hereditary manifestations could succeed are scarce. For example, there were no actionable clues from PPGL genomic landscapes, because they did not reveal any traces of external (read preventable) mutagens (3, 71, 74). Yet because pseudohypoxic TCA cycle-related PPGL is fundamentally a metabolic disease, it is tempting to imagine that we could use tailored environmental, dietary, or pharmaceutical strategies to reduce the overall penetrance. Potential mechanisms are succinate dehydrogenase deficiency, accelerated removal of mutated protein by the proteasome, pseudohypoxia, and hypermethylation. One of the most interesting concepts come from B. Baysal, who built on the initial observation by Arias-Stella et al. that showed a positive correlation between high altitude and carotid body size and a correlation between high altitude and increased HN PGL penetrance in SDHD carriers (253, 254). The concept of hypoxic vulnerability in patients with SDHx mutations is also supported by the increased incidence

of HN PGLs among sporadic patients at high altitudes and in disorders with chronic hypoxia, such as congenital cyanotic heart disease (255, 256). Experimental data suggest synergism between hypoxia and succinate accumulation, increasing stabilization of HIFs and methylation of histones and DNA (257). Although these data should not be used in clinical decision making, it may prove to be a potential avenue for future research. The concept of succinate/fumarate ration may also be of interest in the future to monitor therapeutic responses (258). These insights end this review where we started, by highlighting the importance of understanding key disease mechanisms to improve care of patients with PPGL.

Conclusions

The precision medicine approach to PPGLs can now be used for screening, diagnosis, staging, and follow-up in both adult and pediatric patients. Precision therapeutics is the next crucial step, and it has tremendous future potential for transforming the lives of patients with these tumors. While keeping a realistic mindset, it is not hard to be sparked by optimism when there is an exponential increase in therapeutic agents undergoing prospective phase II trials. This is undoubtedly a new era in the care of these patients. Finally, our vision of precision prevention is tightly linked with understanding the biology of the disease, host, and environmental factors. Though still in need of hard work, precision medicine offers the prospect of reaching the ultimate goal: no deaths due to PPGL.

References

- Lenders JW, Duh QY, Eisenhofer G, Gimenez-Roqueplo AP, Grebe SK, Murad MH, Naruse M, Pacak K, Young WF, Jr, Endocrine Society. Pheochromocytoma and paraganglioma: an Endocrine Society clinical practice guideline. J Clin Endocrinol Metab. 2014;99(6):1915–1942.
- Dahia PL. Pheochromocytoma and paraganglioma pathogenesis: learning from genetic heterogeneity. Nat Rev Cancer. 2014;14(2): 108–119.
- Fishbein L, Leshchiner I, Walter V, Danilova L, Robertson AG, Johnson AR, Lichtenberg TM, Murray BA, Ghayee HK, Else T, Ling S, Jefferys SR, de Cubas AA, Wenz B, Korpershoek E, Amelio AL, Makowski L, Rathmell WK, Gimenez-Roqueplo AP, Giordano TJ, Asa SL, Tischler AS, Pacak K, Nathanson KL, Wilkerson MD; Cancer Genome Atlas Research Network. Comprehensive molecular characterization of pheochromocytoma and paraganglioma. *Cancer Cell.* 2017;**31**(2): 181–193.
- Favier J, Amar L, Gimenez-Roqueplo AP. Paraganglioma and phaeochromocytoma: from genetics to personalized medicine. *Nat Rev Endocrinol.* 2015;**11**(2):101–111.

- Lips C, Lentjes E, Hoppener J, Luijt R, Moll F. Familial paragangliomas. *Hered Cancer Clin Pract.* 2006;4: 169–176.
- Beard CM, Sheps SG, Kurland LT, Carney JA, Lie JT. Occurrence of pheochromocytoma in Rochester, Minnesota, 1950 through 1979. *Mayo Clin Proc.* 1983;58(12):802–804.
- Stenström G, Svärdsudd K. Pheochromocytoma in Sweden 1958–1981. An analysis of the National Cancer Registry Data. Acta Med Scand. 1986;220(3):225–232.
- Barontini M, Levin G, Sanso G. Characteristics of pheochromocytoma in a 4- to 20-year-old population. Ann N Y Acad Sci. 2006;1073:30–37.
- Beltsevich DG, Kuznetsov NS, Kazaryan AM, Lysenko MA. Pheochromocytoma surgery: epidemiologic peculiarities in children. *World J Surg.* 2004; 28(6):592–596.
- O'Riordain DS, Young WF, Jr, Grant CS, Carney JA, van Heerden JA. Clinical spectrum and outcome of functional extraadrenal paraganglioma. *World J Surg.* 1996;**20**(7):916–921, discussion 922.
- Amar L, Bertherat J, Baudin E, Ajzenberg C, Bressacde Paillerets B, Chabre O, Chamontin B, Delemer B, Giraud S, Murat A, Niccoli-Sire P, Richard S, Rohmer

V, Sadoul JL, Strompf L, Schlumberger M, Bertagna X, Plouin PF, Jeunemaitre X, Gimenez-Roqueplo AP. Genetic testing in pheochromocytoma or functional paraganglioma. *J Clin Oncol.* 2005;**23**(34): 8812–8818.

- King KS, Prodanov T, Kantorovich V, Fojo T, Hewitt JK, Zacharin M, Wesley R, Lodish M, Raygada M, Gimenez-Roqueplo AP, McCormack S, Eisenhofer G, Milosevic D, Kebebew E, Stratakis CA, Pacak K. Metastatic pheochromocytoma/paraganglioma related to primary tumor development in childhood or adolescence: significant link to SDHB mutations. *I Clin Oncol.* 2011;**29**(31):4137–4142.
- Pacak K, Chrousos G, Koch C, Lenders J, Eisenhofer G. Pheochromocytoma: progress in diagnosis, therapy, and genetics. In *Adrenal disorders*. New York, NY: Springer; 2001;**1**:479–523.
- Goffredo P, Sosa JA, Roman SA. Malignant pheochromocytoma and paraganglioma: a population level analysis of long-term survival over two decades. *J Surg Oncol.* 2013;**107**(6):659–664.
- Gill AJ, Benn DE, Chou A, Clarkson A, Muljono A, Meyer-Rochow GY, Richardson AL, Sidhu SB, Robinson BG, Clifton-Bligh RJ. Immunohistochemistry for SDHB triages genetic testing of SDHB, SDHC,

and SDHD in paraganglioma-pheochromocytoma syndromes. *Hum Pathol.* 2010;**41**(6):805–814.

- Neumann HP, Pawlu C, Peczkowska M, Bausch B, McWhinney SR, Muresan M, Buchta M, Franke G, Klisch J, Bley TA, Hoegerle S, Boedeker CC, Opocher G, Schipper J, Januszewicz A, Eng C; European-American Paraganglioma Study Group. Distinct clinical features of paraganglioma syndromes associated with SDHB and SDHD gene mutations. JAMA. 2004;292(8):943–951.
- Mannelli M, Castellano M, Schiavi F, Filetti S, Giacchè M, Mori L, Pignataro V, Bernini G, Giachè V, Bacca A, Biondi B, Corona G, Di Trapani G, Grossrubatscher E, Reimondo G, Arnaldi G, Giacchetti G, Veglio F, Loli P, Colao A, Ambrosio MR, Terzolo M, Letizia C, Ercolino T, Opocher G, Italian Pheochromocytoma/Paraganglioma Network Clinically guided genetic screening in a large cohort of Italian patients with pheochromocytomas. J Clin Endocrinol Metab. 2009;94(5): 1541–1547.
- Crona J, Nordling M, Maharjan R, Granberg D, Stålberg P, Hellman P, Björklund P. Integrative genetic characterization and phenotype correlations in pheochromocytoma and paraganglioma tumours. *PLoS One.* 2014;9(1):e86756.
- Welander J, Andreasson A, Juhlin CC, Wiseman RW, Bäckdahl M, Höög A, Larsson C, Gimm O, Söderkvist P. Rare germline mutations identified by targeted next-generation sequencing of susceptibility genes in pheochromocytoma and paraganglioma. J Clin Endocrinol Metab. 2014;99(7): E1352–E1360.
- Castro-Vega LJ, Buffet A, De Cubas AA, Cascón A, Menara M, Khalifa E, Amar L, Azriel S, Bourdeau I, Chabre O, Currás-Freixes M, Franco-Vidal V, Guillaud-Bataille M, Simian C, Morin A, Letón R, Gómez-Graña A, Pollard PJ, Rustin P, Robledo M, Favier J, Gimenez-Roqueplo AP. Germline mutations in FH confer predisposition to malignant pheochromocytomas and paragangliomas. *Hum Mol Genet.* 2014; 23(9):2440–2446.
- Clark GR, Sciacovelli M, Gaude E, Walsh DM, Kirby G, Simpson MA, Trembath RC, Berg JN, Woodward ER, Kinning E, Morrison PJ, Frezza C, Maher ER. Germline FH mutations presenting with pheochromocytoma. J Clin Endocrinol Metab. 2014; 99(10):E2046–E2050.
- Turkova H, Prodanov T, Maly M, Martucci V, Adams K, Widimsky J, Jr., Chen CC, Ling A, Kebebew E, Stratakis C, Fojo T, Pacak K. Characteristics and outcomes of metastatic SDHB and sporadic pheochromocytoma/paraganglioma: an NIH study. *Endocr Pract.* 2015;**22**:302–314.
- 23. Ayala-Ramirez M, Feng L, Johnson MM, Ejaz S, Habra MA, Rich T, Busaidy N, Cote GJ, Perrier N, Phan A, Patel S, Waguespack S, Jimenez C. Clinical risk factors for malignancy and overall survival in patients with pheochromocytomas and sympathetic paragangliomas: primary tumor size and primary tumor location as prognostic indicators. *J Clin Endocrinol Metab.* 2011;**96**:717–725.
- Cascón A, Pita G, Burnichon N, Landa I, López-Jiménez E, Montero-Conde C, Leskelä S, Leandro-García LJ, Letón R, Rodríguez-Antona C, Díaz JA, López-Vidriero E, González-Neira A, Velasco A, Matias-Guiu X, Gimenez-Roqueplo AP, Robledo M. Genetics of pheochromocytoma and paraganglioma in Spanish patients. J Clin Endocrinol Metab. 2009;94(5): 1701–1705.
- Cotesta D, Petramala L, Serra V, Pergolini M, Crescenzi E, Zinnamosca L, De Toma G, Ciardi A, Carbone I, Massa R, Filetti S, Letizia C. Clinical experience with pheochromocytoma in a single centre over 16

Crona et al

years. High Blood Press Cardiovasc Prev. 2009;16(4): 183-193.

- Burnichon N, Vescovo L, Amar L, Libé R, de Reynies A, Venisse A, Jouanno E, Laurendeau I, Parfait B, Bertherat J, Plouin PF, Jeunemaitre X, Favier J, Gimenez-Roqueplo AP. Integrative genomic analysis reveals somatic mutations in pheochromocytoma and paraganglioma. *Hum Mol Genet.* 2011; 20(20):3974–3985.
- Muth A, Abel F, Jansson S, Nilsson O, Ahlman H, Wängberg B. Prevalence of germline mutations in patients with pheochromocytoma or abdominal paraganglioma and sporadic presentation: a population-based study in western Sweden. *World J Surg.* 2012;**36**(6):1389–1394.
- Gimenez-Roqueplo AP, Favier J, Rustin P, Rieubland C, Crespin M, Nau V, Khau Van Kien P, Corvol P, Plouin PF, Jeunemaitre X; COMETE Network. Mutations in the SDHB gene are associated with extra-adrenal and/or malignant phaeochromocytomas. *Cancer Res.* 2003;**63**(17):5615–5621.
- Bausch B, Wellner U, Bausch D, Schiavi F, Barontini M, Sanso G, Walz MK, Peczkowska M, Weryha G, Dall'igna P, Cecchetto G, Bisogno G, Moeller LC, Bockenhauer D, Patocs A, Rácz K, Zabolotnyi D, Yaremchuk S, Dzivite-Krisane I, Castinetti F, Taieb D, Malinoc A, von Dobschuetz E, Roessler J, Schmid KW, Opocher G, Eng C, Neumann HP. Long-term prognosis of patients with pediatric pheochromocytoma. *Endocr Relat Cancer.* 2013; **21**(1):17–25.
- Cifici AO, Tanyel FC, Senocak ME, Büyükpamukçu N. Pheochromocytoma in children. J Pediatr Surg. 2001;36(3):447–452.
- Timmers HJ, Brouwers FM, Hermus AR, Sweep FC, Verhofstad AA, Verbeek AL, Pacak K, Lenders JW. Metastases but not cardiovascular mortality reduces life expectancy following surgical resection of apparently benign pheochromocytoma. *Endocr Relat Cancer*. 2008;**15**(4):1127–1133.
- Khorram-Manesh A, Jansson S, Wängberg B, Nilsson O, Tisell LE, Ahlman H. Mortality associated with pheochromocytoma: increased risk for additional tumors. *Ann N Y Acad Sci.* 2006;**1073**:444–448.
- Brouwers FM, Eisenhofer G, Lenders JW, Pacak K. Emergencies caused by pheochromocytoma, neuroblastoma, or ganglioneuroma. *Endocrinol Metab Clin North Am.* 2006;**35**(4):699–724, viii.
- Netterville JL, Jackson CG, Miller FR, Wanamaker JR, Glasscock ME. Vagal paraganglioma: a review of 46 patients treated during a 20-year period. *Arch Otolaryngol Head Neck Surg.* 1998;**124**(10): 1133–1140.
- Amar L, Baudin E, Burnichon N, Peyrard S, Silvera S, Bertherat J, Bertagna X, Schlumberger M, Jeunemaitre X, Gimenez-Roqueplo AP, Plouin PF. Succinate dehydrogenase B gene mutations predict survival in patients with malignant pheochromocytomas or paragangliomas. J Clin Endocrinol Metab. 2007;92: 3822–3828.
- van Hulsteijn LT, Louisse A, Havekes B, Kaptein AA, Jansen JC, Hes FJ, Smit JW, Corssmit EP. Quality of life is decreased in patients with paragangliomas. *Eur J Endocrinol.* 2013;**168**(5):689–697.
- van Hulsteijn LT, Heesterman B, Jansen JC, Bayley JP, Hes FJ, Corssmit EP, Dekkers OM. No evidence for increased mortality in SDHD variant carriers compared with the general population. *Eur J Hum Genet.* 2015;**23**(12):1713–1716.
- Stolk RF, Bakx C, Mulder J, Timmers HJ, Lenders JW. Is the excess cardiovascular morbidity in pheochromocytoma related to blood pressure or to catecholamines? J Clin Endocrinol Metab. 2013;98(3): 1100–1106.

New Perspectives on Pheochromocytoma/Paraganglioma

- Nomura K, Kimura H, Shimizu S, Kodama H, Okamoto T, Obara T, Takano K. Survival of patients with metastatic malignant pheochromocytoma and efficacy of combined cyclophosphamide, vincristine, and dacarbazine chemotherapy. J Clin Endocrinol Metab. 2009;94(8):2850–2856.
- van Hulsteijn LT, Dekkers OM, Hes FJ, Smit JW, Corssmit EP. Risk of malignant paraganglioma in SDHB-mutation and SDHD-mutation carriers: a systematic review and meta-analysis. J Med Genet. 2012;49(12):768–776.
- Taïeb D, Kaliski A, Boedeker CC, Martucci V, Fojo T, Adler JR, Jr, Pacak K. Current approaches and recent developments in the management of head and neck paragangliomas. *Endocr Rev.* 2014;**35**(5): 795–819.
- Binderup ML, Jensen AM, Budtz-Jørgensen E, Bisgaard ML. Survival and causes of death in patients with von Hippel–Lindau disease. J Med Genet. 2017;54(1): 11–18.
- Thosani S, Ayala-Ramirez M, Palmer L, Hu MI, Rich T, Gagel RF, Cote G, Waguespack SG, Habra MA, Jimenez C. The characterization of pheochromocytoma and its impact on overall survival in multiple endocrine neoplasia type 2. J Clin Endocrinol Metab. 2013;98(11):E1813–E1819.
- Burnichon N, Brière JJ, Libé R, Vescovo L, Rivière J, Tissier F, Jouanno E, Jeunemaitre X, Bénit P, Tzagoloff A, Rustin P, Bertherat J, Favier J, Gimenez-Roqueplo AP. SDHA is a tumor suppressor gene causing paraganglioma. *Hum Mol Genet.* 2010;**19**(15): 3011–3020.
- 45. Astuti D, Latif F, Dallol A, Dahia PL, Douglas F, George E, Sköldberg F, Husebye ES, Eng C, Maher ER. Gene mutations in the succinate dehydrogenase subunit SDHB cause susceptibility to familial pheochromocytoma and to familial paraganglioma. *Am J Hum Genet.* 2001;**69**(1):49–54.
- Niemann S, Müller U. Mutations in SDHC cause autosomal dominant paraganglioma, type 3. Nat Genet. 2000;26(3):268–270.
- Baysal BE, Ferrell RE, Willett-Brozick JE, Lawrence EC, Myssiorek D, Bosch A, van der Mey A, Taschner PE, Rubinstein WS, Myers EN, Richard CW III, Cornelisse CJ, Devilee P, Devlin B. Mutations in SDHD, a mitochondrial complex II gene, in hereditary paraganglioma. *Science*. 2000;**287**(5454):848–851.
- Hao HX, Khalimonchuk O, Schraders M, Dephoure N, Bayley JP, Kunst H, Devilee P, Cremers CW, Schiffman JD, Bentz BG, Gygi SP, Winge DR, Kremer H, Rutter J. SDH5, a gene required for flavination of succinate dehydrogenase, is mutated in paraganglioma. *Science*. 2009;**325**:1139–1142.
- Letouzé E, Martinelli C, Loriot C, Burnichon N, Abermil N, Ottolenghi C, Janin M, Menara M, Nguyen AT, Benit P, Buffet A, Marcaillou C, Bertherat J, Amar L, Rustin P, De Reyniès A, Gimenez-Roqueplo AP, Favier J. SDH mutations establish a hypermethylator phenotype in paraganglioma. *Cancer Cell*. 2013;**23**(6):739–752.
- Cascón A, Comino-Méndez I, Currás-Freixes M, de Cubas AA, Contreras L, Richter S, Peitzsch M, Mancikova V, Inglada-Pérez L, Pérez-Barrios A, Calatayud M, Azriel S, Villar-Vicente R, Aller J, Setién F, Moran S, Garcia JF, Río-Machín A, Letón R, Gómez-Graña Á, Apellániz-Ruiz M, Roncador G, Esteller M, Rodríguez-Antona C, Satrústegui J, Eisenhofer G, Urioste M, Robledo M. Whole-exome sequencing identifies MDH2 as a new familial paraganglioma gene. J Natl Cancer Inst. 2015;107(5): 107.
- Selak MA, Armour SM, MacKenzie ED, Boulahbel H, Watson DG, Mansfield KD, Pan Y, Simon MC, Thompson CB, Gottlieb E. Succinate links TCA

cycle dysfunction to oncogenesis by inhibiting HIFalpha prolyl hydroxylase. *Cancer Cell.* 2005;**7**(1): 77–85.

- Latif F, Tory K, Gnarra J, Yao M, Duh FM, Orcutt ML, Stackhouse T, Kuzmin I, Modi W, Geil L, et al. Identification of the von Hippel–Lindau disease tumor suppressor gene. *Science*. 1993;**260**(5112): 1317–1320.
- 53. Hes FJ, van der Luijt RB, Janssen AL, Zewald RA, de Jong GJ, Lenders JW, Links TP, Luyten GP, Sijmons RH, Eussen HJ, Halley DJ, Lips CJ, Pearson PL, van den Ouweland AM, Majoor-Krakauer DF. Frequency of Von Hippel–Lindau germline mutations in classic and non-classic Von Hippel–Lindau disease identified by DNA sequencing, Southern blot analysis and multiplex ligation-dependent probe amplification. *Clin Genet.* 2007;**72**(2):122–129.
- Jochmanová I, Yang C, Zhuang Z, Pacak K. Hypoxiainducible factor signaling in pheochromocytoma: turning the rudder in the right direction. J Natl Cancer Inst. 2013;105(17):1270–1283.
- Zhuang Z, Yang C, Lorenzo F, Merino M, Fojo T, Kebebew E, Popovic V, Stratakis CA, Prchal JT, Pacak K. Somatic HIF2A gain-of-function mutations in paraganglioma with polycythemia. N Engl J Med. 2012;367:922–930.
- Pacak K, Jochmanova I, Prodanov T, Yang C, Merino MJ, Fojo T, Prchal JT, Tischler AS, Lechan RM, Zhuang Z. New syndrome of paraganglioma and somatostatinoma associated with polycythemia. *J Clin Oncol.* 2013;**31**(13):1690–1698.
- Fliedner SM, Shankavaram U, Marzouca G, Elkahloun A, Jochmanova I, Daerr R, Linehan WM, Timmers H, Tischler AS, Papaspyrou K, Brieger J, de Krijger R, Breza J, Eisenhofer G, Zhuang Z, Lehnert H, Pacak K. Hypoxia-inducible factor 2α mutation-related paragangliomas classify as discrete pseudohypoxic subcluster. Neoplasia. 2016;18(9):567–576.
- Ladroue C, Carcenac R, Leporrier M, Gad S, Le Hello C, Galateau-Salle F, Feunteun J, Pouysségur J, Richard S, Gardie B. PHD2 mutation and congenital erythrocytosis with paraganglioma. N Engl J Med. 2008;359(25):2685–2692.
- Yang C, Zhuang Z, Fliedner SM, Shankavaram U, Sun MG, Bullova P, Zhu R, Elkahloun AG, Kourlas PJ, Merino M, Kebebew E, Pacak K. Germ-line PHD1 and PHD2 mutations detected in patients with pheochromocytoma/paraganglioma-polycythemia. J Mol Med (Berl). 2015;93(1):93–104.
- Mulligan LM, Kwok JB, Healey CS, Elsdon MJ, Eng C, Gardner E, Love DR, Mole SE, Moore JK, Papi L, et al. Germ-line mutations of the RET proto-oncogene in multiple endocrine neoplasia type 2A. *Nature.* 1993; 363(6428):458–460.
- Santoro M, Carlomagno F, Romano A, Bottaro DP, Dathan NA, Grieco M, Fusco A, Vecchio G, Matoskova B, Kraus MH, et al. Activation of RET as a dominant transforming gene by germline mutations of MEN2A and MEN2B. *Science*. 1995; 267(5196):381–383.
- Wallace MR, Marchuk DA, Andersen LB, Letcher R, Odeh HM, Saulino AM, Fountain JW, Brereton A, Nicholson J, Mitchell AL, et al. Type 1 neurofibromatosis gene: identification of a large transcript disrupted in three NF1 patients. *Science*. 1990; 249(4965):181–186.
- Qin Y, Yao L, King EE, Buddavarapu K, Lenci RE, Chocron ES, Lechleiter JD, Sass M, Aronin N, Schiavi F, Boaretto F, Opocher G, Toledo RA, Toledo SP, Stiles C, Aguiar RC, Dahia PL. Germline mutations in TMEM127 confer susceptibility to pheochromocytoma. Nat Genet. 2010;42(3):229–233.
- 64. Comino-Méndez I, Gracia-Aznárez FJ, Schiavi F, Landa I, Leandro-García LJ, Letón R, Honrado E,

Ramos-Medina R, Caronia D, Pita G, Gómez-Graña A, de Cubas AA, Inglada-Pérez L, Maliszewska A, Taschin E, Bobisse S, Pica G, Loli P, Hernández-Lavado R, Díaz JA, Gómez-Morales M, González-Neira A, Roncador G, Rodríguez-Antona C, Benítez J, Mannelli M, Opocher G, Robledo M, Cascón A. Exome sequencing identifies MAX mutations as a cause of hereditary pheochromocytoma. *Nat Genet.* 2011;**43**(7):663–667.

- Califano D, Rizzo C, D'Alessio A, Colucci-D'Amato GL, Cali G, Bartoli PC, Santelli G, Vecchio G, de Franciscis V. Signaling through Ras is essential for ret oncogene-induced cell differentiation in PC12 cells. J Biol Chem. 2000;275(25):19297–19305.
- Martin GA, Viskochil D, Bollag G, McCabe PC, Crosier WJ, Haubruck H, Conroy L, Clark R, O'Connell P, Cawthon RM, et al. The GAP-related domain of the neurofibromatosis type 1 gene product interacts with ras p21. *Cell*. 1990;**63**(4): 843–849.
- Segouffin-Cariou C, Billaud M. Transforming ability of MEN2A-RET requires activation of the phosphatidylinositol 3-kinase/AKT signaling pathway. *J Biol Chem.* 2000;**275**(5):3568–3576.
- Qin Y, Deng Y, Ricketts CJ, Srikantan S, Wang E, Maher ER, Dahia PL. The tumor susceptibility gene TMEM127 is mutated in renal cell carcinomas and modulates endolysosomal function. *Hum Mol Genet.* 2014;**23**(9):2428–2439.
- Burnichon N, Cascón A, Schiavi F, Morales NP, 69. Comino-Méndez I, Abermil N, Inglada-Pérez L, de Cubas AA, Amar L, Barontini M, de Quirós SB, Bertherat J, Bignon YJ, Blok MJ, Bobisse S, Borrego S, Castellano M, Chanson P, Chiara MD, Corssmit EP, Giacchè M, de Krijger RR, Ercolino T, Girerd X, Gómez-García EB, Gómez-Graña A, Guilhem I, Hes FI. Honrado E. Korpershoek E. Lenders IW. Letón R. Mensenkamp AR, Merlo A, Mori L, Murat A, Pierre P, Plouin PF, Prodanov T, Quesada-Charneco M, Oin N. Rapizzi E. Raymond V. Reisch N. Roncador G. Ruiz-Ferrer M, Schillo F, Stegmann AP, Suarez C, Taschin E, Timmers HJ, Tops CM, Urioste M, Beuschlein F, Pacak K, Mannelli M, Dahia PL, Opocher G. Fisenhofer G. Gimenez-Roqueplo AP. Robledo M. MAX mutations cause hereditary and sporadic pheochromocytoma and paraganglioma. Clin Cancer Res. 2012;18(10):2828-2837.
- Crona J, Delgado Verdugo A, Maharjan R, Stålberg P, Granberg D, Hellman P, Björklund P. Somatic mutations in H-RAS in sporadic pheochromocytoma and paraganglioma identified by exome sequencing. J Clin Endocrinol Metab. 2013;98(7): E1266–E1271.
- Castro-Vega LJ, Letouzé E, Burnichon N, Buffet A, Disderot PH, Khalifa E, Loriot C, Elarouci N, Morin A, Menara M, Lepoutre-Lussey C, Badoual C, Sibony M, Dousset B, Libé R, Zinzindohoue F, Plouin PF, Bertherat J, Amar L, de Reyniès A, Favier J, Gimenez-Roqueplo AP. Multi-omics analysis defines core genomic alterations in pheochromocytomas and paragangliomas. *Nat Commun.* 2015;**6**:6044.
- Toledo RA, Qin Y, Cheng ZM, Gao Q, Iwata S, Silva GM, Prasad ML, Ocal IT, Rao S, Aronin N, Barontini M, Bruder J, Reddick RL, Chen Y, Aguiar RC, Dahia PL. Recurrent mutations of chromatin-remodeling genes and kinase receptors in pheochromocytomas and paragangliomas. *Clin Cancer Res.* 2016;**22**(9): 2301–2310.
- Schlisio S, Kenchappa RS, Vredeveld LC, George RE, Stewart R, Greulich H, Shahriari K, Nguyen NV, Pigny P, Dahia PL, Pomeroy SL, Maris JM, Look AT, Meyerson M, Peeper DS, Carter BD, Kaelin WG, Jr. The kinesin KIF1Bbeta acts downstream from EglN3

to induce apoptosis and is a potential 1p36 tumor suppressor. *Genes Dev.* 2008;**22**(7):884–893.

- Flynn A, Benn D, Clifton-Bligh R, Robinson B, Trainer AH, James P, Hogg A, Waldeck K, George J, Li J, Fox SB, Gill AJ, McArthur G, Hicks RJ, Tothill RW. The genomic landscape of phaeochromocytoma. *J Pathol.* 2015;**236**(1):78–89.
- 75. Zheng S, Cherniack AD, Dewal N, Moffitt RA, Danilova L, Murray BA, Lerario AM, Else T, Knijnenburg TA, Ciriello G, Kim S, Assie G, Morozova O, Akbani R, Shih J, Hoadley KA, Choueiri TK, Waldmann J, Mete O, Robertson AG, Wu HT, Raphael BJ, Shao L, Meyerson M, Demeure MJ, Beuschlein F, Gill AJ, Sidhu SB, Almeida MQ, Fragoso MC, Cope LM, Kebebew E, Habra MA, Whitsett TG, Bussey KJ, Rainey WE, Asa SL, Bertherat J, Fassnacht M, Wheeler DA, Hammer GD, Giordano TJ, Verhaak RG; Cancer Genome Atlas Research Network. Comprehensive pan-genomic characterization of adrenocortical carcinoma [published correction appears in Cancer Cell. 2016;30(2): 363]. *Cancer Cell.* 2016;29(5):723–736.
- Lawrence MS, Stojanov P, Mermel CH, Robinson JT, Garraway LA, Golub TR, Meyerson M, Gabriel SB, Lander ES, Getz G. Discovery and saturation analysis of cancer genes across 21 tumour types. *Nature*. 2014;505(7484):495–501.
- Fishbein L, Khare S, Wubbenhorst B, DeSloover D, D'Andrea K, Merrill S, Cho NW, Greenberg RA, Else T, Montone K, LiVolsi V, Fraker D, Daber R, Cohen DL, Nathanson KL Whole-exome sequencing identifies somatic ATRX mutations in pheochromocytomas and paragangliomas. *Nat Commun.* 2015;**6**:6140.
- 78. Juhlin CC, Stenman A, Haglund F, Clark VE, Brown TC, Baranoski J, Bilguvar K, Goh G, Welander J, Svahn F, Rubinstein JC, Caramuta S, Yasuno K, Günel M, Bäckdahl M, Gimm O, Söderkvist P, Prasad ML, Korah R, Lifton RP, Carling T. Whole-exome sequencing defines the mutational land-scape of pheochromocytoma and identifies KMT2D as a recurrently mutated gene. *Genes Chromosomes Cancer*. 2015;**54**(9):542–554.
- 79. Papathomas TG, Oudijk L, Zwarthoff EC, Post E, Duijkers FA, van Noesel MM, Hofland LJ, Pollard PJ, Maher ER, Restuccia DF, Feelders RA, Franssen GJ, Timmers HJ, Sleijfer S, de Herder WW, de Krijger RR, Dinjens WN, Korpershoek E. Telomerase reverse transcriptase promoter mutations in tumors originating from the adrenal gland and extra-adrenal paraganglia. *Endocr Relat Cancer.* 2014;**21**(4): 653–661.
- Björklund P, Pacak K, Crona J. Precision medicine in pheochromocytoma and paraganglioma: current and future concepts. J Intern Med. 2016;280(6): 559–573.
- Crona J, Backman S, Maharjan R, Mayrhofer M, Stålberg P, Isaksson A, Hellman P, Björklund P. Spatiotemporal heterogeneity characterizes the genetic landscape of pheochromocytoma and defines early events in tumorigenesis. *Clin Cancer Res.* 2015;**21**(19):4451–4460.
- Killian JK, Kim SY, Miettinen M, Smith C, Merino M, Tsokos M, Quezado M, Smith WI, Jr, Jahromi MS, Xekouki P, Szarek E, Walker RL, Lasota J, Raffeld M, Klotzle B, Wang Z, Jones L, Zhu Y, Wang Y, Waterfall JJ, O'Sullivan MJ, Bibikova M, Pacak K, Stratakis C, Janeway KA, Schiffman JD, Fan JB, Helman L, Meltzer PS. Succinate dehydrogenase mutation underlies global epigenomic divergence in gastrointestinal stromal tumor. *Cancer Discov.* 2013;3(6):648–657.
- de Cubas AA, Korpershoek E, Inglada-Pérez L, Letouzé E, Currás-Freixes M, Fernández AF, Comino-Méndez I, Schiavi F, Mancikova V, Eisenhofer G, Mannelli M, Opocher G, Timmers H, Beuschlein F, de

Krijger R, Cascon A, Rodríguez-Antona C, Fraga MF, Favier J, Gimenez-Roqueplo AP, Robledo M. DNA methylation profiling in pheochromocytoma and paraganglioma reveals diagnostic and prognostic markers. *Clin Cancer Res.* 2015;**21**(13): 3020–3030.

- Backman S, Maharjan R, Falk-Delgado A, Crona J, Cupisti K, Stålberg P, Hellman P, Björklund P. Global DNA methylation analysis identifies two discrete clusters of pheochromocytoma with distinct genomic and genetic alterations. Sci Rep. 2017;7:44943.
- 85. Dahia PL, Ross KN, Wright ME, Hayashida CY, Santagata S, Barontini M, Kung AL, Sanso G, Powers JF, Tischler AS, Hodin R, Heitritter S, Moore F, Dluhy R, Sosa JA, Ocal IT, Benn DE, Marsh DJ, Robinson BG, Schneider K, Garber J, Arum SM, Korbonits M, Grossman A, Pigny P, Toledo SP, Nosé V, Li C, Stiles CDA. A HIF1alpha regulatory loop links hypoxia and mitochondrial signals in pheochromocytomas. PLoS Genet. 2005;1(1):72–80.
- 86. Eisenhofer G, Huynh TT, Pacak K, Brouwers FM, Walther MM, Linehan WM, Munson PJ, Mannelli M, Goldstein DS, Elkahloun AG. Distinct gene expression profiles in norepinephrine- and epinephrine-producing hereditary and sporadic pheochromocytomas: activation of hypoxia-driven angiogenic pathways in von Hippel–Lindau syndrome. Endocr Relat Cancer. 2004;**11**(4):897–911.
- Elston MS, Meyer-Rochow GY, Conaglen HM, Clarkson A, Clifton-Bligh RJ, Conaglen JV, Gill AJ. Increased SSTR2A and SSTR3 expression in succinate dehydrogenase-deficient pheochromocytomas and paragangliomas. *Hum Pathol.* 2015;46(3): 390–396.
- Epelbaum J, Bertherat J, Prevost G, Kordon C, Meyerhof W, Wulfsen I, Richter D, Plouin PF. Molecular and pharmacological characterization of somatostatin receptor subtypes in adrenal, extraadrenal, and malignant pheochromocytomas. J Clin Endocrinol Metab. 1995;80(6):1837–1844.
- Reubi JC, Waser B, Khosla S, Kvols L, Goellner JR, Krenning E, Lamberts S. In vitro and in vivo detection of somatostatin receptors in pheochromocytomas and paragangliomas. J Clin Endocrinol Metab. 1992;74(5):1082–1089.
- Janssen I, Blanchet EM, Adams K, Chen CC, Millo CM, Herscovitch P, Taieb D, Kebebew E, Lehnert H, Fojo AT, Pacak K. Superiority of [68Ga]-DOTATATE PET/CT to other functional imaging modalities in the localization of SDHB-associated metastatic pheochromocytoma and paraganglioma. *Clin Cancer Res.* 2015;**21**(17):3888–3895.
- Janssen I, Chen CC, Taieb D, Patronas NJ, Millo CM, Adams KT, Nambuba J, Herscovitch P, Sadowski SM, Fojo AT, Buchmann I, Kebebew E, Pacak K. 68Ga-DOTATATE PET/CT in the localization of head and neck paragangliomas compared with other functional imaging modalities and CT/MRI. J Nucl Med. 2016;57:186–191.
- Janssen I, Chen CC, Millo CM, Ling A, Taieb D, Lin FI, Adams KT, Wolf KI, Herscovitch P, Fojo AT, Buchmann I, Kebebew E, Pacak K. PET/CT comparing (68)Ga-DOTATATE and other radiopharmaceuticals and in comparison with CT/MRI for the localization of sporadic metastatic pheochromocytoma and paraganglioma. *Eur J Nucl Med Mol Imaging*. 2016;**43**(10):1784–1791.
- Hofman MS, Kong G, Neels OC, Eu P, Hong E, Hicks RJ. High management impact of Ga-68 DOTATATE (GaTate) PET/CT for imaging neuroendocrine and other somatostatin expressing tumours. J Med Imaging Radiat Oncol. 2012;56(1):40–47.
- 94. Mundschenk J, Unger N, Schulz S, Höllt V, Schulz S, Steinke R, Lehnert H. Somatostatin receptor

subtypes in human pheochromocytoma: subcellular expression pattern and functional relevance for octreotide scintigraphy. *J Clin Endocrinol Metab.* 2003;**88**(11):5150–5157.

- van der Harst E, de Herder WW, Bruining HA, Bonjer HJ, de Krijger RR, Lamberts SW, van de Meiracker AH, Boomsma F, Stijnen T, Krenning EP, Bosman FT, Kwekkeboom DJ. [(123)I]metaiodobenzylguanidine and [(111)In]octreotide uptake in benign and malignant pheochromocytomas. J Clin Endocrinol Metab. 2001;86(2):685–693.
- Eisenhofer G, Pacak K, Huynh TT, Qin N, Bratslavsky G, Linehan WM, Mannelli M, Friberg P, Grebe SK, Timmers HJ, Bornstein SR, Lenders JW. Catecholamine metabolomic and secretory phenotypes in phaeochromocytoma. *Endocr Relat Cancer*. 2010; 18(1):97–111.
- Timmers HJ, Kozupa A, Eisenhofer G, Raygada M, Adams KT, Solis D, Lenders JW, Pacak K. Clinical presentations, biochemical phenotypes, and genotype-phenotype correlations in patients with succinate dehydrogenase subunit B-associated pheochromocytomas and paragangliomas. J Clin Endocrinol Metab. 2007;92(3):779–786.
- Eisenhofer G, Goldstein DS, Sullivan P, Csako G, Brouwers FM, Lai EW, Adams KT, Pacak K. Biochemical and clinical manifestations of dopamineproducing paragangliomas: utility of plasma methoxytyramine. J Clin Endocrinol Metab. 2005; 90(4):2068–2075.
- Eisenhofer G, Lenders JW, Timmers H, Mannelli M, Grebe SK, Hofbauer LC, Bornstein SR, Tiebel O, Adams K, Bratslavsky G, Linehan WM, Pacak K. Measurements of plasma methoxytyramine, normetanephrine, and metanephrine as discriminators of different hereditary forms of pheochromocytoma. *Clin Chem.* 2011;**57**:411–420.
- Badenhop RF, Jansen JC, Fagan PA, Lord RS, Wang ZG, Foster WJ, Schofield PR. The prevalence of SDHB, SDHC, and SDHD mutations in patients with head and neck paraganglioma and association of mutations with clinical features. J Med Genet. 2004; 41(7):e99.
- Jochmanova I, Pacak K. Pheochromocytoma: the first metabolic endocrine cancer. *Clin Cancer Res.* 2016;**22**(20):5001–5011.
- 102. Lussey-Lepoutre C, Hollinshead KE, Ludwig C, Menara M, Morin A, Castro-Vega LJ, Parker SJ, Janin M, Martinelli C, Ottolenghi C, Metallo C, Gimenez-Roqueplo AP, Favier J, Tennant DA. Loss of succinate dehydrogenase activity results in dependency on pyruvate carboxylation for cellular anabolism. *Nat Commun.* 2015;**6**:8784.
- 103. Favier J, Brière JJ, Burnichon N, Rivière J, Vescovo L, Benit P, Giscos-Douriez I, De Reyniès A, Bertherat J, Badoual C, Tissier F, Amar L, Libé R, Plouin PF, Jeunemaitre X, Rustin P, Gimenez-Roqueplo AP. The Warburg effect is genetically determined in inherited pheochromocytomas. *PLoS One.* 2009; **4**(9):e7094.
- 104. van Berkel A, Rao JU, Kusters B, Demir T, Visser E, Mensenkamp AR, van der Laak JA, Oosterwijk E, Lenders JW, Sweep FC, Wevers RA, Hermus AR, Langenhuijsen JF, Kunst DP, Pacak K, Gotthardt M, Timmers HJ. Correlation between in vivo 18F-FDG PET and immunohistochemical markers of glucose uptake and metabolism in pheochromocytoma and paraganglioma. J Nucl Med. 2014;55: 1253–1259.
- 105. Timmers HJ, Kozupa A, Chen CC, Carrasquillo JA, Ling A, Eisenhofer G, Adams KT, Solis D, Lenders JW, Pacak K. Superiority of fluorodeoxyglucose positron emission tomography to other functional imaging techniques in the evaluation of metastatic SDHB-

associated pheochromocytoma and paraganglioma. *J Clin Oncol.* 2007;**25**(16):2262–2269.

- Lam AK. Update on adrenal tumours in 2017 World Health Organization (WHO) of endocrine tumours. *Endocr Pathol.* 2017.
- 107. Eisenhofer G, Huynh TT, Hiroi M, Pacak K. Understanding catecholamine metabolism as a guide to the biochemical diagnosis of pheochromocytoma. *Rev Endocr Metab Disord*. 2001;**2**(3):297–311.
- Lenders JW, Eisenhofer G, Mannelli M, Pacak K. Phaeochromocytoma. Lancet. 2005;366(9486): 665–675.
- 109. Eisenhofer G, Walther MM, Huynh TT, Li ST, Bornstein SR, Vortmeyer A, Mannelli M, Goldstein DS, Linehan WM, Lenders JW, Pacak K. Pheochromocytomas in von Hippel–Lindau syndrome and multiple endocrine neoplasia type 2 display distinct biochemical and clinical phenotypes. J Clin Endocrinol Metab. 2001;86(5):1999–2008.
- Lloyd RV, Osamura RY, Kloppel G, Rosai J. WHO Classification of Tumours: Pathology and Genetics of Tumours of Endocrine Organs. 4th ed. Lyon, France: IARC; 2017.
- 111. DeLellis R, Lloyd R, Heitz P, Eng C. Pathology and Genetics of Tumours of Endocrine Organs (IARC/ World Health Organization Classification of Tumours). Lyon, France: IARC Press; 2004.
- 112. Jimenez C, Libutti SK, Landry CS, Lloyd RV, McKay RR, Rohren E, Seethala RR, Wang TS, Chen H, Perrier ND, Amin MB, Edge S, Greene F, Byrd DR, Brookland RK, Washington MK, Gershenwald JE, Compton CC, Hess KR, Sullivan DC, Jessup JM, Brierley JD, Gaspar LE, Schilsky RL, Balch CM, Winchester DP, Asare EA, Madera M, Gress DM, Meyer LR, eds. AJCC Cancer Staging Manual. 8th ed. New York, NY: Springer; 2016;919–927.
- Roman-Gonzalez A, Jimenez C. Malignant pheochromocytoma-paraganglioma: pathogenesis, TNM staging, and current clinical trials. *Curr Opin Endocrinol Diabetes Obes*. 2017;**24**(3):174–183.
- Eisenhofer G, Peitzsch M. Laboratory evaluation of pheochromocytoma and paraganglioma. *Clin Chem.* 2014;**60**(12):1486–1499.
- 115. Plouin PF, Amar L, Dekkers OM, Fassnacht M, Gimenez-Roqueplo AP, Lenders JW, Lussey-Lepoutre C, Steichen O; Guideline Working Group. European Society of Endocrinology Clinical Practice Guideline for long-term follow-up of patients operated on for a phaeochromocytoma or a paraganglioma. *Eur J Endocrinol.* 2016;**174**(5):G1–G10.
- 116. Toledo RA, Burnichon N, Cascon A, Benn DE, Bayley JP, Welander J, Tops CM, Firth H, Dwight T, Ercolino T, Mannelli M, Opocher G, Clifton-Bligh R, Gimm O, Maher ER, Robledo M, Gimenez-Roqueplo AP, Dahia PL. Consensus Statement on nextgeneration-sequencing-based diagnostic testing of hereditary phaeochromocytomas and paragangliomas. Nat Rev Endocrinol. 2017;13(4):233–247.
- 117. Collins FS, Varmus H. A new initiative on precision medicine. N Engl J Med. 2015;**372**(9):793-795.
- Zuber S, Wesley R, Prodanov T, Eisenhofer G, Pacak K, Kantorovich V. Clinical utility of chromogranin A in SDHx-related paragangliomas. *Eur J Clin Invest.* 2014;44(4):365–371.
- Hsiao RJ, Parmer RJ, Takiyyuddin MA, O'Connor DT. Chromogranin A storage and secretion: sensitivity and specificity for the diagnosis of pheochromocytoma. *Medicine (Baltimore)*. 1991;**70**(1):33–45.
- Weise M, Merke DP, Pacak K, Walther MM, Eisenhofer G. Utility of plasma free metanephrines for detecting childhood pheochromocytoma. J Clin Endocrinol Metab. 2002;87(5):1955–1960.
- 121. Lenders JW, Pacak K, Walther MM, Linehan WM, Mannelli M, Friberg P, Keiser HR, Goldstein DS,

Eisenhofer G. Biochemical diagnosis of pheochromocytoma: which test is best? JAMA. 2002;**287**(11): 1427–1434.

- 122. Eisenhofer G, Lenders JW, Linehan WM, Walther MM, Goldstein DS, Keiser HR. Plasma normetanephrine and metanephrine for detecting pheochromocytoma in von Hippel–Lindau disease and multiple endocrine neoplasia type 2. N Engl J Med. 1999;**340**(24):1872–1879.
- 123. Pacak K, Ilias I, Adams KT, Eisenhofer G. Biochemical diagnosis, localization and management of pheochromocytoma: focus on multiple endocrine neoplasia type 2 in relation to other hereditary syndromes and sporadic forms of the tumour. *J Intern Med.* 2005;**257**(1):60–68.
- 124. Timmers HJ, Pacak K, Huynh TT, Abu-Asab M, Tsokos M, Merino MJ, Baysal BE, Adams KT, Eisenhofer G. Biochemically silent abdominal paragangliomas in patients with mutations in the succinate dehydrogenase subunit B gene. J Clin Endocrinol Metab. 2008;93(12):4826–4832.
- 125. Haissaguerre M, Courel M, Caron P, Denost S, Dubessy C, Gosse P, Appavoupoulle V, Belleannée G, Jullié ML, Montero-Hadjadje M, Yon L, Corcuff JB, Fagour C, Mazerolles C, Wagner T, Nunes ML, Anouar Y, Tabarin A. Normotensive incidentally discovered pheochromocytomas display specific biochemical, cellular, and molecular characteristics. J Clin Endocrinol Metab. 2013;98(11):4346–4354.
- 126. Qin N, de Cubas AA, Garcia-Martin R, Richter S, Peitzsch M, Menschikowski M, Lenders JW, Timmers HJ, Mannelli M, Opocher G, Economopoulou M, Siegert G, Chavakis T, Pacak K, Robledo M, Eisenhofer G. Opposing effects of HIF1alpha and HIF2alpha on chromaffin cell phenotypic features and tumor cell proliferation: insights from MYC-associated factor X. Int J Cancer. 2014;135:2054–2064.
- Huber K. The sympathoadrenal cell lineage: specification, diversification, and new perspectives. *Dev Biol.* 2006;**298**(2):335–343.
- Axelrod J. Methylation reactions in the formation and metabolism of catecholamines and other biogenic amines. *Pharmacol Rev.* 1966;18(1):95–113.
- 129. Sue M, Martucci V, Frey F, Lenders JM, Timmers HJ, Peczkowska M, Prejbisz A, Swantje B, Bornstein SR, Arlt W, Fassnacht M, Beuschlein F, Robledo M, Pacak K, Eisenhofer G. Lack of utility of SDHB mutation testing in adrenergic metastatic phaeochromocytoma. Eur J Endocrinol. 2015;**172**(2):89–95.
- 130. Schovanek J, Martucci V, Wesley R, Fojo T, Del Rivero J, Huynh T, Adams K, Kebebew E, Frysak Z, Stratakis CA, Pacak K. The size of the primary tumor and age at initial diagnosis are independent predictors of the metastatic behavior and survival of patients with SDHB-related pheochromocytoma and paraganglioma: a retrospective cohort study. BMC Cancer. 2014;**14**:523.
- 131. Blaschko H. The specific action of L-dopa decarboxylase. J Physiol. 1939;**96**:50P-51P.
- 132. Feldman JM, Blalock JA, Zern RT, Shelburne JD, Gaede JT, Farrell RE, Wells SA, Jr. Deficiency of dopamine-beta-hydroxylase. A new mechanism for normotensive pheochromocytomas. *Am J Clin Pathol.* 1979;**72**(2):175–185.
- 133. Eisenhofer G, Keiser H, Friberg P, Mezey E, Huynh TT, Hiremagalur B, Ellingson T, Duddempudi S, Eijsbouts A, Lenders JW. Plasma metanephrines are markers of pheochromocytoma produced by catechol-O-methyltransferase within tumors. J Clin Endocrinol Metab. 1998;83(6):2175–2185.
- Eisenhofer G, Lenders JW, Siegert G, Bornstein SR, Friberg P, Milosevic D, Mannelli M, Linehan WM, Adams K, Timmers HJ, Pacak K. Plasma methoxytyramine: a novel biomarker of metastatic

pheochromocytoma and paraganglioma in relation to established risk factors of tumour size, location and SDHB mutation status. *Eur J Cancer.* 2012;**48**: 1739–1749.

- Carney JA, Sheps SG, Go VL, Gordon H. The triad of gastric leiomyosarcoma, functioning extra-adrenal paraganglioma and pulmonary chondroma. N Engl J Med. 1977;296(26):1517–1518.
- McWhinney SR, Pasini B, Stratakis CA; International Carney Triad and Carney-Stratakis Syndrome Consortium. Familial gastrointestinal stromal tumors and germ-line mutations. N Engl J Med. 2007; 357(10):1054–1056.
- 137. Boikos SA, Pappo AS, Killian JK, LaQuaglia MP, Weldon CB, George S, Trent JC, von Mehren M, Wright JA, Schiffman JD, Raygada M, Pacak K, Meltzer PS, Miettinen MM, Stratakis C, Janeway KA, Helman LJ. Molecular subtypes of KIT/PDGFRA wild-type gastrointestinal stromal tumors: a report from the National Institutes of Health Gastrointestinal Stromal Tumor Clinic. JAMA Oncol. 2016;**2**(7):922–928.
- 138. Killian JK, Miettinen M, Walker RL, Wang Y, Zhu YJ, Waterfall JJ, Noyes N, Retnakumar P, Yang Z, Smith WI, Jr, Killian MS, Lau CC, Pineda M, Walling J, Stevenson H, Smith C, Wang Z, Lasota J, Kim SY, Boikos SA, Helman LJ, Meltzer PS. Recurrent epimutation of SDHC in gastrointestinal stromal tumors. *Sci Transl Med*. 2014;**6**(268):268ra177.
- 139. Haller F, Moskalev EA, Faucz FR, Barthelmeß S, Wiemann S, Bieg M, Assie G, Bertherat J, Schaefer IM, Otto C, Rattenberry E, Maher ER, Ströbel P, Werner M, Carney JA, Hartmann A, Stratakis CA, Agaimy A. Aberrant DNA hypermethylation of SDHC: a novel mechanism of tumor development in Carney triad. *Endocr Relat Cancer.* 2014;21(4): 567–577.
- 140. Bausch B, Schiavi F, Ni Y, Welander J, Patocs A, Ngeow J, Wellner U, Malinoc A, Taschin E, Barbon G, Lanza V, Söderkvist P, Stenman A, Larsson C, Svahn F, Chen JL, Marquard J, Fraenkel M, Walter MA, Peczkowska M, Prejbisz A, Jarzab B, Hasse-Lazar K, Petersenn S, Moeller LC, Meyer A, Reisch N, Trupka A, Brase C, Galiano M, Preuss SF, Kwok P, Lendvai N, Berisha G, Makay Ö, Boedeker CC, Weryha G, Racz K, Januszewicz A, Walz MK, Gimm O, Opocher G, Eng C, Neumann HP; European-American-Asian Pheochromocytoma-Paraganglioma Registry Study Group. Clinical characterization of the pheochro mocytoma and paraganglioma susceptibility genes SDHA, TMEM127, MAX, and SDHAF2 for geneinformed prevention. JAMA Oncol. 2017.
- 141. Tufton N, Ghelani R, Srirangalingam U, Kumar AV, Drake WM, Iacovazzo D, Skordilis K, Berney D, Al-Mrayat M, Khoo B, Akker SA. SDHA mutated paragangliomas may be at high risk of metastasis. *Endocr Relat Cancer*. 2017;**24**(7):L43–L49.
- 142. Korpershoek E, Favier J, Gaal J, Burnichon N, van Gessel B, Oudijk L, Badoual C, Gadessaud N, Venisse A, Bayley JP, van Dooren MF, de Herder WW, Tissier F, Plouin PF, van Nederveen FH, Dinjens WN, Gimenez-Roqueplo AP, de Krijger RR. SDHA immunohistochemistry detects germline SDHA gene mutations in apparently sporadic paragangliomas and pheochromocytomas. J Clin Endocrinol Metab. 2011;**96**(9):E1472–E1476.
- 143. Pantaleo MA, Astolfi A, Indio V, Moore R, Thiessen N, Heinrich MC, Gnocchi C, Santini D, Catena F, Formica S, Martelli PL, Casadio R, Pession A, Biasco G. SDHA loss-of-function mutations in KIT-PDGFRA wild-type gastrointestinal stromal tumors identified by massively parallel sequencing. J Natl Cancer Inst. 2011;103: 983–987.

- 144. Benn DE, Gimenez-Roqueplo AP, Reilly JR, Bertherat J, Burgess J, Byth K, Croxson M, Dahia PL, Elston M, Gimm O, Henley D, Herman P, Murday V, Niccoli-Sire P, Pasieka JL, Rohmer V, Tucker K, Jeunemaitre X, Marsh DJ, Plouin PF, Robinson BG. Clinical presentation and penetrance of pheochromocytoma/ paraganglioma syndromes. J Clin Endocrinol Metab. 2006;91(3):827–836.
- 145. Ricketts CJ, Forman JR, Rattenberry E, Bradshaw N, Lalloo F, Izatt L, Cole TR, Armstrong R, Kumar VK, Morrison PJ, Atkinson AB, Douglas F, Ball SG, Cook J, Srirangalingam U, Killick P, Kirby G, Aylwin S, Woodward ER, Evans DG, Hodgson SV, Murday V, Chew SL, Connell JM, Blundell TL, Macdonald F, Maher ER. Tumor risks and genotype– phenotype–proteotype analysis in 358 patients with germline mutations in SDHB and SDHD. *Hum Mutat.* 2010;**31**(1):41–51.
- 146. Schiavi F, Milne RL, Anda E, Blay P, Castellano M, Opocher G, Robledo M, Cascón A. Are we overestimating the penetrance of mutations in SDHB? *Hum Mutat.* 2010;**31**(6):761–762.
- 147. Rijken JA, Niemeijer ND, Corssmit EP, Jonker MA, Leemans CR, Menko FH, Hensen EF. Low penetrance of paraganglioma and pheochromocytoma in an extended kindred with a germline SDHB exon 3 deletion. *Clin Genet.* 2016;**89**(1):128–132.
- 148. Solis DC, Burnichon N, Timmers HJ, Raygada MJ, Kozupa A, Merino MJ, Makey D, Adams KT, Venisse A, Gimenez-Roqueplo AP, Pacak K. Penetrance and clinical consequences of a gross SDHB deletion in a large family. *Clin Genet.* 2009;**75**(4):354–363.
- 149. Rijken JA, Niemeijer ND, Jonker MA, Eijkelenkamp K, Jansen JC, van Berkel A, Kunst HPM, Bisschop P, Kerstens MN, Dreijerink KMA, van Dooren MF, van der Horst-Schrivers ANA, Hes FJ, Rene Leemans C, Corssmit EPM, Hensen EF. The penetrance of paraganglioma and pheochromocytoma in SDHB germline mutation carriers. *Clin Genet.* 2017.
- 150. Jochmanova I, Wolf KI, King KS, Nambuba J, Wesley R, Martucci V, Raygada M, Adams KT, Prodanov T, Fojo AT, Lazurova I, Pacak K. SDHB-related pheochromocytoma and paraganglioma penetrance and genotype-phenotype correlations. J Cancer Res Clin Oncol. 2017;**143**(8):1421–1435.
- Niemann S, Steinberger D, Müller U. PGL3, a third, not maternally imprinted locus in autosomal dominant paraganglioma. *Neurogenetics*. 1999;2(3): 167–170.
- 152. Hensen EF, van Duinen N, Jansen JC, Corssmit EP, Tops CM, Romijn JA, Vriends AH, van der Mey AG, Cornelisse CJ, Devilee P, Bayley JP. High prevalence of founder mutations of the succinate dehydrogenase genes in the Netherlands. *Clin Genet.* 2012;**81**:284–288.
- Mannelli M, Ercolino T, Giachè V, Simi L, Cirami C, Parenti G. Genetic screening for pheochromocytoma: should SDHC gene analysis be included? J Med Genet. 2007;44(9):586–587.
- 154. van Baars F, Cremers C, van den Broek P, Geerts S, Veldman J. Genetic aspects of nonchromaffin paraganglioma. *Hum Genet.* 1982;**60**(4):305–309.
- 155. Bayley JP, Kunst HP, Cascon A, Sampietro ML, Gaal J, Korpershoek E, Hinojar-Gutierrez A, Timmers HJ, Hoefsloot LH, Hermsen MA, Suárez C, Hussain AK, Vriends AH, Hes FJ, Jansen JC, Tops CM, Corssmit EP, de Knijff P, Lenders JW, Cremers CW, Devilee P, Dinjens WN, de Krijger RR, Robledo M. SDHAF2 mutations in familial and sporadic paraganglioma and phaeochromocytoma. *Lancet Oncol.* 2010;**11**(4): 366–372.
- 156. Casey R, Garrahy A, Tuthill A, O'Halloran D, Joyce C, Casey MB, O'Shea P, Bell M. Universal genetic screening uncovers a novel presentation of an

SDHAF2 mutation. J Clin Endocrinol Metab. 2014; **99**(7):E1392–E1396.

- 157. Tomlinson IP, Alam NA, Rowan AJ, Barclay E, Jaeger EE, Kelsell D, Leigh I, Gorman P, Lamlum H, Rahman S, Roylance RR, Olpin S, Bevan S, Barker K, Hearle N, Houlston RS, Kiuru M, Lehtonen R, Karhu A, Vilkki S, Laiho P, Eklund C, Vierimaa O, Aittomäki K, Hietala M, Sistonen P, Paetau A, Salovaara R, Herva R, Launonen V, Aaltonen LA; Multiple Leiomyoma Consortium. Germline mutations in FH predispose to dominantly inherited uterine fibroids, skin leiomyomata and papillary renal cell cancer. Nat Genet. 2002;**30**(4):406–410.
- 158. Muller M, Ferlicot S, Guillaud-Bataille M, Le Teuff G, Genestie C, Deveaux S, Slama A, Poulalhon N, Escudier B, Albiges L, Soufir N, Avril MF, Gardie B, Saldana C, Allory Y, Gimenez-Roqueplo AP, Bressacde Paillerets B, Richard S, Benusiglio PR. Reassessing the clinical spectrum associated with hereditary leiomyomatosis and renal cell carcinoma syndrome in French FH mutation carriers. *Clin Genet.* 2017.
- Aufforth RD, Ramakant P, Sadowski SM, Mehta A, Trebska-McGowan K, Nilubol N, Pacak K, Kebebew E. Pheochromocytoma screening initiation and frequency in von Hippel–Lindau syndrome. J Clin Endocrinol Metab. 2015;100(12):4498–4504.
- Nielsen SM, Rhodes L, Blanco I, Chung WK, Eng C, Maher ER, Richard S, Giles RH. Von Hippel–Lindau disease: genetics and role of genetic counseling in a multiple neoplasia syndrome. J Clin Oncol. 2016; 34(18):2172–2181.
- 161. Taïeb D, Yang C, Delenne B, Zhuang Z, Barlier A, Sebag F, Pacak K. First report of bilateral pheochromocytoma in the clinical spectrum of HIF2Arelated polycythemia–paraganglioma syndrome. *J Clin Endocrinol Metab.* 2013;**98**(5):E908–E913.
- 162. Buffet A, Smati S, Mansuy L, Ménara M, Lebras M, Heymann MF, Simian C, Favier J, Murat A, Cariou B, Gimenez-Roqueplo AP. Mosaicism in HIF2A-related polycythemia-paraganglioma syndrome. J Clin Endocrinol Metab. 2014;99(2):E369–E373.
- 163. Därr R, Nambuba J, Del Rivero J, Janssen I, Merino M, Todorovic M, Balint B, Jochmanova I, Prchal JT, Lechan RM, Tischler AS, Popovic V, Miljic D, Adams KT, Prall FR, Ling A, Golomb MR, Ferguson M, Nilubol N, Chen CC, Chew E, Taïeb D, Stratakis CA, Fojo T, Yang C, Kebebew E, Zhuang Z, Pacak K. Novel insights into the polycythemia–paraganglioma– somatostatinoma syndrome. *Endocr Relat Cancer*. 2016;**23**(12):899–908.
- Mukherjee S, Zakalik D. RET codon 804 mutations in multiple endocrine neoplasia 2: genotypephenotype correlations and implications in clinical management. *Clin Genet.* 2011;**79**(1):1–16.
- 165. Ponder BA. The phenotypes associated with ret mutations in the multiple endocrine neoplasia type 2 syndrome. *Cancer Res.* 1999;**59**:1736s-1741s; discussion 1742s.
- 166. Toledo SP, Lourenço DM, Jr, Sekiya T, Lucon AM, Baena ME, Castro CC, Bortolotto LA, Zerbini MC, Siqueira SA, Toledo RA, Dahia PL. Penetrance and clinical features of pheochromocytoma in a sixgeneration family carrying a germline TMEM127 mutation. J Clin Endocrinol Metab. 2015;100(2): E308–E318.
- 167. Yao L, Schiavi F, Cascon A, Qin Y, Inglada-Pérez L, King EE, Toledo RA, Ercolino T, Rapizzi E, Ricketts CJ, Mori L, Giacchè M, Mendola A, Taschin E, Boaretto F, Loli P, Iacobone M, Rossi GP, Biondi B, Lima-Junior JV, Kater CE, Bex M, Vikkula M, Grossman AB, Gruber SB, Barontini M, Persu A, Castellano M, Toledo SP, Maher ER, Mannelli M, Opocher G, Robledo M, Dahia PL. Spectrum and prevalence of FP/TMEM127 gene mutations in pheochromocytomas

and paragangliomas. *JAMA*. 2010;**304**(23):2611–2619.

- 168. Castinetti F, Kroiss A, Kumar R, Pacak K, Taieb D. 15 years of paraganglioma: imaging and imaging-based treatment of pheochromocytoma and paraganglioma. *Endocr Relat Cancer*. 2015;**22**(4): T135–T145.
- 169. Janssen I, Chen CC, Zhuang Z, Millo CM, Wolf K, Ling A, Lin FI, Adams KT, Herscovitch P, Feelders RA, Fojo AT, Taieb D, Kebebew E, Pacak K. Functional imaging signature of patients presenting with polycythemia/paraganglioma syndromes. J Nucl Med. 2017.
- 170. Jalil ND, Pattou FN, Combemale F, Chapuis Y, Henry JF, Peix JL, Proye CA. Effectiveness and limits of preoperative imaging studies for the localisation of pheochromocytomas and paragangliomas: a review of 282 cases. French Association of Surgery (AFC), and The French Association of Endocrine Surgeons (AFCE). *Eur J Surg.* 1998;**164**:23–28.
- 171. Ganguly A, Henry DP, Yune HY, Pratt JH, Grim CE, Donohue JP, Weinberger MH. Diagnosis and localization of pheochromocytoma. Detection by measurement of urinary norepinephrine excretion during sleep, plasma norepinephrine concentration and computerized axial tomography (CT-scan). Am J Med. 1979;67(1):21–26.
- 172. Shulkin BL, Koeppe RA, Francis IR, Deeb GM, Lloyd RV, Thompson NW. Pheochromocytomas that do not accumulate metaiodobenzylguanidine: localization with PET and administration of FDG. *Radiology*. 1993;**186**(3):711–715.
- 173. Timmers HJ, Chen CC, Carrasquillo JA, Whatley M, Ling A, Eisenhofer G, King KS, Rao JU, Wesley RA, Adams KT, Pacak K. Staging and functional characterization of pheochromocytoma and paraganglioma by ¹⁸F-fluorodeoxyglucose (¹⁸F-FDG) positron emission tomography. J Natl Cancer Inst. 2012;**104**(9):700–708.
- 174. Naji M, Zhao C, Welsh SJ, Meades R, Win Z, Ferrarese A, Tan T, Rubello D, Al-Nahhas A. 68Ga-DOTA-TATE PET vs. 123I-MIBG in identifying malignant neural crest tumours. *Mol Imaging Biol.* 2011;**13**(4): 769–775
- 175. Gimenez-Roqueplo AP, Caumont-Prim A, Houzard C, Hignette C, Hernigou A, Halimi P, Niccoli P, Leboulleux S, Amar L, Borson-Chazot F, Cardot-Bauters C, Delemer B, Chabolle F, Coupier I, Libe R, Peitzsch M, Peyrard S, Tenenbaum F, Plouin PF, Chatellier G, Rohmer V; EVA Investigators. Imaging work-up for screening of paraganglioma and pheochromocytoma in SDHx mutation carriers: a multicenter prospective study from the PGL. J Clin Endocrinol Metab. 2013;98(1):E162–E173.
- Oberg K. Molecular imaging radiotherapy: theranostics for personalized patient management of neuroendocrine tumors (NETs). *Theranostics*. 2012; 2(5):448–458.
- 177. Krenning EP, Valkema R, Kooij PP, Breeman WA, Bakker WH, de Herder WW, van Eijck CH, Kwekkeboom DJ, de Jong M, Jamar F, Pauwels S. The role of radioactive somatostatin and its analogues in the control of tumor growth. *Recent Results Cancer Res.* 2000;**153**: 1–13.
- 178. Krenning EP, de Jong M, Kooij PP, Breeman WA, Bakker WH, de Herder WW, van Eijck CH, Kwekkeboom DJ, Jamar F, Pauwels S, Valkema R. Radiolabelled somatostatin analogue(s) for peptide receptor scintigraphy and radionuclide therapy. Ann Oncol. 1999;10(suppl 2):S23–29.
- 179. Strosberg J, El-Haddad G, Wolin E, Hendifar A, Yao J, Chasen B, Mittra E, Kunz PL, Kulke MH, Jacene H, Bushnell D, O'Dorisio TM, Baum RP, Kulkarni HR, Caplin M, Lebtahi R, Hobday T, Delpassand E, Van

Cutsem E, Benson A, Srirajaskanthan R, Pavel M, Mora J, Berlin J, Grande E, Reed N, Seregni E, Öberg K, Lopera Sierra M, Santoro P, Thevenet T, Erion JL, Ruszniewski P, Kwekkeboom D, Krenning E; NETTER-1 Trial Investigators. Phase 3 trial of (177) Lu-Dotatate for midgut neuroendocrine tumors. N Engl J Med. 2017;**376**(2):125–135.

- 180. Brabander T, van der Zwan WA, Teunissen JJM, Kam BLR, Feelders RA, de Herder WW, van Eijck CHJ, Franssen GJH, Krenning EP, Kwekkeboom DJ. Long-term efficacy, survival, and safety of [¹⁷⁷Lu-DOTA⁰,Tyr³] octreotate in patients with gastroenteropancreatic and bronchial neuroendocrine tumors. *Clin Cancer Res.* doi: 10.1158/1078-0432.CCR-16-2743
- 181. Bodei L, Kidd M, Paganelli G, Grana CM, Drozdov I, Cremonesi M, Lepensky C, Kwekkeboom DJ, Baum RP, Krenning EP, Modlin IM. Long-term tolerability of PRRT in 807 patients with neuroendocrine tumours: the value and limitations of clinical factors. *Eur J Nucl Med Mol Imaging*. 2015;**42**(1):5–19.
- 182. Amar L, Servais A, Gimenez-Roqueplo AP, Zinzindohoue F, Chatellier G, Plouin PF. Year of diagnosis, features at presentation, and risk of recurrence in patients with pheochromocytoma or secreting paraganglioma. J Clin Endocrinol Metab. 2005;**90**: 2110–2116.
- 183. Obara T, Kanbe M, Okamoto T, Ito Y, Yamashita T, Ito K, Hirose K, Yamazaki K, Hagihara J, Kusakabe K, et al. Surgical strategy for pheochromocytoma: emphasis on the pledge of flank extraperitoneal approach in selected patients. Surgery. 1995;**118**(6): 1083–1089.
- 184. Amar L, Lussey-Lepoutre C, Lenders JW, Djadi-Prat J, Plouin PF, Steichen O. Management of endocrine disease: recurrence or new tumors after complete resection of pheochromocytomas and paragangliomas: a systematic review and meta-analysis. *Eur J Endocrinol.* 2016;**175**(4):R135–R145.
- 185. Assadipour Y, Sadowski SM, Alimchandani M, Quezado M, Steinberg SM, Nilubol N, Patel D, Prodanov T, Pacak K, Kebebew E SDHB mutation status and tumor size but not tumor grade are important predictors of clinical outcome in pheochromocytoma and abdominal paraganglioma. Surgery. 2017;161(1):230–239.
- 186. Thompson LD. Pheochromocytoma of the Adrenal Gland Scaled Score (PASS) to separate benign from malignant neoplasms: a clinicopathologic and immunophenotypic study of 100 cases. Am J Surg Pathol. 2002;**26**(5):551–566.
- 187. Kimura N, Takayanagi R, Takizawa N, Itagaki E, Katabami T, Kakoi N, Rakugi H, Ikeda Y, Tanabe A, Nigawara T, Ito S, Kimura I, Naruse M; Phaeochromocytoma Study Group in Japan. Pathological grading for predicting metastasis in phaeochromocytoma and paraganglioma. *Endocr Relat Cancer*. 2014;**21**(3):405–414.
- Eisenhofer G, Tischler AS. Neuroendocrine cancer. Closing the GAPP on predicting metastases. Nat Rev Endocrinol. 2014;10(6):315–316.
- 189. Plouin PF, Duclos JM, Soppelsa F, Boublil G, Chatellier G. Factors associated with perioperative morbidity and mortality in patients with pheochromocytoma: analysis of 165 operations at a single center. J Clin Endocrinol Metab. 2001;86(4):1480–1486.
- 190. Goldstein RE, O'Neill JA, Jr., Holcomb GW, III, Morgan WM, III, Neblett WW, III, Oates JA, Brown N, Nadeau J, Smith B, Page DL, Abumrad NN, Scott HW, Jr. Clinical experience over 48 years with pheochromocytoma. Ann Surg. 1999;229:755–764; discussion 764–756.
- Pacak K. Preoperative management of the pheochromocytoma patient. J Clin Endocrinol Metab. 2007;92(11):4069–4079.

- 192. Majtan B, Zelinka T, Rosa J, Petrák O, Krátká Z, Štrauch B, Tuka V, Vránková A, Michalský D, Novák K, Wichterle D, Widimský J, Jr, Holaj R. Long-term effect of adrenalectomy on cardiovascular remodeling in patients with pheochromocytoma. J Clin Endocrinol Metab. 2017;**102**(4):1208–1217.
- 193. Castinetti F, Qi XP, Walz MK, Maia AL, Sansó G, Peczkowska M, Hasse-Lazar K, Links TP, Dvorakova S, Toledo RA, Mian C, Bugalho MJ, Wohllk N, Kollyukh O, Canu L, Loli P, Bergmann SR, Biarnes Costa J, Makay O, Patocs A, Pfeifer M, Shah NS, Cuny T, Brauckhoff M. Bausch B. von Dobschuetz E. Letizia C. Barczynski M, Alevizaki MK, Czetwertynska M, Ugurlu MU, Valk G, Plukker JT, Sartorato P, Sigueira DR, Barontini M, Szperl M, Jarzab B, Verbeek HH, Zelinka T, Vlcek P, Toledo SP, Coutinho FL, Mannelli M, Recasens M, Demarquet L, Petramala L, Yaremchuk S, Zabolotnyi D, Schiavi F, Opocher G, Racz K, Januszewicz A, Weryha G, Henry JF, Brue T, Conte-Devolx B, Eng C, Neumann HP. Outcomes of adrenal-sparing surgery or total adrenalectomy in phaeochromocytoma associated with multiple endocrine neoplasia type 2: an international retrospective population-based study. Lancet Oncol. 2014;15(6):648-655.
- 194. Walz MK, Alesina PF, Wenger FA, Deligiannis A, Szuczik E, Petersenn S, Ommer A, Groeben H, Peitgen K, Janssen OE, Philipp T, Neumann HP, Schmid KW, Mann K. Posterior retroperitoneoscopic adrenalectomy: results of 560 procedures in 520 patients. *Surgery*. 2006;**140**(6):943–948, discussion 948–950.
- 195. Moore MG, Netterville JL, Mendenhall WM, Isaacson B, Nussenbaum B. Head and neck paragangliomas: an update on evaluation and management. Otolaryngol Head Neck Surg. 2016;154(4): 597–605.
- 196. Dupin C, Lang P, Dessard-Diana B, Simon JM, Cuenca X, Mazeron JJ, Feuvret L. Treatment of head and neck paragangliomas with external beam radiation therapy. Int J Radiat Oncol Biol Phys. 2014; 89(2):353–359.
- 197. Vogel J, Atanacio AS, Prodanov T, Turkbey BI, Adams K, Martucci V, Camphausen K, Fojo AT, Pacak K, Kaushal A. External beam radiation therapy in treatment of malignant pheochromocytoma and paraganglioma. *Front Oncol.* 2014;**4**:166.
- 198. Hescot S, Leboulleux S, Amar L, Vezzosi D, Borget I, Bournaud-Salinas C, de la Fouchardiere C, Libé R, Do Cao C, Niccoli P, Tabarin A, Raingeard I, Chougnet C, Giraud S, Gimenez-Roqueplo AP, Young J, Borson-Chazot F, Bertherat J, Wemeau JL, Bertagna X, Plouin PF, Schlumberger M, Baudin E; French group of Endocrine and Adrenal Tumors (Groupe des Tumeurs Endocrines-Reseau National des Tumeurs Endocrines and Cortico-Medullo Tumeurs Endocrines networks). One-year progression-free survival of therapy-naive patients with malignant pheochromocytoma and paraganglioma. J Clin Endocrinol Metab. 2013;**98**(10):4006–4012.
- 199. Hamidi O, Young WF, Jr, Iñiguez-Ariza NM, Kittah NE, Gruber L, Bancos C, Tamhane S, Bancos I. Malignant pheochromocytoma and paraganglioma: 272 patients over 55 years. J Clin Endocrinol Metab.
- 200. Rednam SP, Erez A, Druker H, Janeway KA, Kamihara J, Kohlmann WK, Nathanson KL, States U, Tomlinson GE, Villani A, Voss SD, Schiffman JD, Wasserman JD. Von Hippel–Lindau and hereditary pheochromocytoma/paraganglioma syndromes: clinical features, genetics, and surveillance recommendations in childhood. *Clin Cancer Res.* 2017;**23**(12): e68–e75.
- Gonias S, Goldsby R, Matthay KK, Hawkins R, Price D, Huberty J, Damon L, Linker C, Sznewajs A, Shiboski S, Fitzgerald P. Phase II study of high-dose

[1311]metaiodobenzylguanidine therapy for patients with metastatic pheochromocytoma and paraganglioma. J Clin Oncol. 2009;**27**(25):4162–4168.

- 202. Krempf M, Lumbroso J, Mornex R, Brendel AJ, Wemeau JL, Delisle MJ, Aubert B, Carpentier P, Fleury-Goyon MC, Gibold C, et al. Treatment of malignant pheochromocytoma with [¹³¹]]metaiodobenzylguanidine: a French multicenter study. J Nucl Biol Med. 1991;**35**:284–287.
- Loh KC, Fitzgerald PA, Matthay KK, Yeo PP, Price DC. The treatment of malignant pheochromocytoma with iodine-131 metaiodobenzylguanidine (¹³¹I-MIBG): a comprehensive review of 116 reported patients. *J Endocrinol Invest.* 1997;**20**(11): 648–658.
- 204. Barrett JA, Joyal JL, Hillier SM, Maresca KP, Femia FJ, Kronauge JF, Boyd M, Mairs RJ, Babich JW. Comparison of high-specific-activity ultratrace ^{123/131}I-MIBG and carrier-added ^{123/131}I-MIBG on efficacy, pharmacokinetics, and tissue distribution. *Cancer Biother Radiopharm.* 2010;**25**(3):299–308.
- 205. Jimenez C, Pryma DA, Sullivan DC, Schwarz JK, Noto RB, Stambler N, Armor T, Jensen JD, Israel RJ. 2015 long term follow-up of a pivotal phase 2 study of Ultratrace[®] lobenguane I-131 (AZEDRA TM) in patients with malignant relapsed/refractory pheochromocytoma (pheo)/paraganglioma (para). In: Adrenal Tumors: Clinical Implications of the Recent Molecular and Genetic Findings; Endocrine Society's 97th Annual Meeting and Expo; March 5–8, 2015; San Diego, CA.
- 206. van Essen M, Krenning EP, Kooij PP, Bakker WH, Feelders RA, de Herder WW, Wolbers JG, Kwekkeboom DJ. Effects of therapy with [177Lu-DOTA0, Tyr3] octreotate in patients with paraganglioma, meningioma, small cell lung carcinoma, and melanoma. J Nucl Med. 2006;47:1599–1606.
- 207. Zovato S, Kumanova A, Demattè S, Sansovini M, Bodei L, Di Sarra D, Casagranda E, Severi S, Ambrosetti A, Schiavi F, Opocher G, Paganelli G. Peptide receptor radionuclide therapy (PRRT) with 177Lu-DOTATATE in individuals with neck or mediastinal paraganglioma (PGL). *Horm Metab Res.* 2012;**44**(5):411–414.
- Forrer F, Riedweg I, Maecke HR, Mueller-Brand J. Radiolabeled DOTATOC in patients with advanced paraganglioma and pheochromocytoma. *Q J Nucl Med Mol Imaging*. 2008;**52**(4):334–340.
- 209. Kong G, Grozinsky-Glasberg S, Hofman MS, Callahan J, Meirovitz A, Maimon O, Pattison DA, Gross DJ, Hicks RJ. Efficacy of peptide receptor radionuclide therapy (PRRT) for functional metastatic paraganglioma and phaeochromocytoma. J Clin Endocrinol Metab.
- 210. Niemeijer ND, Alblas G, van Hulsteijn LT, Dekkers OM, Corssmit EP. Chemotherapy with cyclophosphamide, vincristine and dacarbazine for malignant paraganglioma and pheochromocytoma: systematic review and meta-analysis. *Clin Endocrinol (Oxf)*. 2014;**81**(5):642–651.
- Averbuch SD, Steakley CS, Young RC, Gelmann EP, Goldstein DS, Stull R, Keiser HR. Malignant pheochromocytoma: effective treatment with a combination of cyclophosphamide, vincristine, and dacarbazine. Ann Intern Med. 1988;109(4):267–273.
- 212. Huang H, Abraham J, Hung E, Averbuch S, Merino M, Steinberg SM, Pacak K, Fojo T. Treatment of malignant pheochromocytoma/paraganglioma with cyclophosphamide, vincristine, and dacarbazine: recommendation from a 22-year follow-up of 18 patients. *Cancer.* 2008;**113**(8):2020–2028.
- Hadoux J, Favier J, Scoazec JY, Leboulleux S, Al Ghuzlan A, Caramella C, Deandreis D, Borget I, Loriot C, Chougnet C, Letouze E, Young J, Amar L, Bertherat J, Libe R, Dumont F, Deschamps F,

Schlumberger M, Gimenez-Roqueplo AP, Baudin E. SDHB mutations are associated with response to temozolomide in patients with metastatic pheochromocytoma or paraganglioma. *Int J Cancer*. 2014; **135**:2711–2720.

- 214. Ayala-Ramirez M, Chougnet CN, Habra MA, Palmer JL, Leboulleux S, Cabanillas ME, Caramella C, Anderson P, Al Ghuzlan A, Waguespack SG, Deandreis D, Baudin E, Jimenez C. Treatment with sunitinib for patients with progressive metastatic pheochromocytomas and sympathetic paragangliomas. J Clin Endocrinol Metab. 2012; **97**: 4040–4050.
- Jasim S, Suman VJ, Jimenez C, Harris P, Sideras K, Burton JK, Worden FP, Auchus RJ, Bible KC. Phase II trial of pazopanib in advanced/progressive malignant pheochromocytoma and paraganglioma. *Endocrine*. 2017;**57**(2):220–225.
- Gutmann DH, Aylsworth A, Carey JC, Korf B, Marks J, Pyeritz RE, Rubenstein A, Viskochil D. The diagnostic evaluation and multidisciplinary management of neurofibromatosis 1 and neurofibromatosis 2. JAMA. 1997;278(1):51–57.
- 217. Brandi ML, Gagel RF, Angeli A, Bilezikian JP, Beck-Peccoz P, Bordi C, Conte-Devolx B, Falchetti A, Gheri RG, Libroia A, Lips CJ, Lombardi G, Mannelli M, Pacini F, Ponder BA, Raue F, Skogseid B, Tamburrano G, Thakker RV, Thompson NW, Tomassetti P, Tonelli F, Wells SA, Jr, Marx SJ. Guidelines for diagnosis and therapy of MEN type 1 and type 2. J Clin Endocrinol Metab. 2001; 86(12):5658–5671.
- 218. Nationella rekommendationer för genetisk utredning av paragangliom/ feokromocytom samt kontrollprogram för friska anlagsbärare av ett anlag i SDHx-, TMEM127 och MAX-genema. http://sfmgse/download/ riktlinjer/Cancergenetik/Arftligt-feokromocytomparagangliom_170627.pdf.
- Jasperson KW, Kohlmann W, Gammon A, Slack H, Buchmann L, Hunt J, Kirchhoff AC, Baskin H, Shaaban A, Schiffman JD. Role of rapid sequence whole-body MRI screening in SDH-associated hereditary paraganglioma families. *Fam Cancer*. 2014; 13(2):257–265.
- 220. Koschmann C, Calinescu AA, Nunez FJ, Mackay A, Fazal-Salom J, Thomas D, Mendez F, Kamran N, Dzaman M, Mulpuri L, Krasinkiewicz J, Doherty R, Lemons R, Brosnan-Cashman JA, Li Y, Roh S, Zhao L, Appelman H, Ferguson D, Gorbunova V, Meeker A, Jones C, Lowenstein PR, Castro MG. ATRX loss promotes tumor growth and impairs nonhomologous end joining DNA repair in glioma. *Sci Transl Med.* 2016;**8**(328):328ra28.
- 221. Mateo J, Carreira S, Sandhu S, Miranda S, Mossop H, Perez-Lopez R, Nava Rodrigues D, Robinson D, Omlin A, Tunariu N, Boysen G, Porta N, Flohr P, Gillman A, Figueiredo I, Paulding C, Seed G, Jain S, Ralph C, Protheroe A, Hussain S, Jones R, Elliott T, McGovern U, Bianchini D, Goodall J, Zafeiriou Z, Williamson CT, Ferraldeschi R, Riisnaes R, Ebbs B, Fowler G, Roda D, Yuan W, Wu YM, Cao X, Brough R, Pemberton H, A'Hern R, Swain A, Kunju LP, Eeles R, Attard G, Lord CJ, Ashworth A, Rubin MA, Knudsen KE, Feng FY, Chinnaiyan AM, Hall E, de Bono JS. DNA-repair defects and olaparib in metastatic prostate cancer. N Engl J Med. 2015;**373**(18): 1697–1708.
- 222. Flynn RL, Cox KE, Jeitany M, Wakimoto H, Bryll AR, Ganem NJ, Bersani F, Pineda JR, Suvà ML, Benes CH, Haber DA, Boussin FD, Zou L. Alternative lengthening of telomeres renders cancer cells hypersensitive to ATR inhibitors. *Science*. 2015;**347**(6219): 273–277.
- 223. Lussey-Lepoutre C, Bellucci A, Morin A, Buffet A, Amar L, Janin M, Ottolenghi C, Zinzindohoué F,

Autret G, Burnichon N, Robidel E, Banting B, Fontaine S, Cuenod CA, Benit P, Rustin P, Halimi P, Fournier L, Gimenez-Roqueplo AP, Favier J, Tavitian B. In vivo detection of succinate by magnetic resonance spectroscopy as a hallmark of SDHx mutations in paraganglioma. *Clin Cancer Res.* 2016; **22**(5):1120–1129.

- 224. Imperiale A, Moussallieh FM, Roche P, Battini S, Cicek AE, Sebag F, Brunaud L, Barlier A, Elbayed K, Loundou A, Bachellier P, Goichot B, Stratakis CA, Pacak K, Namer IJ, Taïeb D. Metabolome profiling by HRMAS NMR spectroscopy of pheochromocytomas and paragangliomas detects SDH deficiency: clinical and pathophysiological implications. *Neoplasia*. 2015;**17**(1):55–65.
- 225. Schovanek J, Bullova P, Tayem Y, Giubellino A, Wesley R, Lendvai N, Nölting S, Kopacek J, Frysak Z, Pommier Y, Kummar S, Pacak K. Inhibitory effect of the noncamptothecin topoisomerase I inhibitor LMP-400 on female mice models and human pheochromocytoma cells. *Endocrinology*. 2015; **156**(11):4094–4104.
- 226. Scheuermann TH, Li Q, Ma HW, Key J, Zhang L, Chen R, Garcia JA, Naidoo J, Longgood J, Frantz DE, Tambar UK, Gardner KH, Bruick RK. Allosteric inhibition of hypoxia inducible factor-2 with small molecules. *Nat Chem Biol.* 2013;9(4):271–276.
- 227. Sapieha P, Sirinyan M, Hamel D, Zaniolo K, Joyal JS, Cho JH, Honoré JC, Kermorvant-Duchemin E, Varma DR, Tremblay S, Leduc M, Rihakova L, Hardy P, Klein WH, Mu X, Mamer O, Lachapelle P, Di Polo A, Beauséjour C, Andelfinger G, Mitchell G, Sennlaub F, Chemtob S. The succinate receptor GPR91 in neurons has a major role in retinal angiogenesis. *Nat Med.* 2008;**14**(10):1067–1076.
- 228. Oudard S, Elaidi R, Brizard M, Le Rest C, Caillet V, Deveaux S, Benoit G, Corréas JM, Benoudiba F, David P, Gaudric A, Hammel P, Joly D, Timsit MO, Méjean A, Richard S. Sunitinib for the treatment of benign and malignant neoplasms from von Hippel–Lindau disease: a single-arm, prospective phase II clinical study from the PREDIR group. *Oncotarget.* 2016;**7**(51):85306–85317.
- 229. Choueiri TK, Fay AP, Gagnon R, Lin Y, Bahamon B, Brown V, Rosenberg JE, Hutson TE, Baker-Neblett KL, Carpenter C, Liu Y, Pandite L, Signoretti S. The role of aberrant VHL/HIF pathway elements in predicting clinical outcome to pazopanib therapy in patients with metastatic clear-cell renal cell carcinoma. *Clin Cancer Res.* 2013;**19**(18):5218–5226.
- Van Essen M, Krenning EP, De Jong M, Valkema R, Kwekkeboom DJ. Peptide receptor radionuclide therapy with radiolabelled somatostatin analogues in patients with somatostatin receptor positive tumours. Acta Oncol. 2007;46(6):723–734.
- 231. Nicolas G, Kaul F, Mena R, Bouterfa H, Fani M, Wild D. First clinical data on ⁶⁸Ga-labeled somatostatin receptor antagonists: a phase I/II study comparing ⁶⁸Ga-OPS202 with ⁶⁸Ga-DOTATOC PET/CT. J Nucl Med. 2015;**56**(3):266.
- 232. Kratochwil C, Giesel FL, Bruchertseifer F, Mier W, Apostolidis C, Boll R, Murphy K, Haberkorn U, Morgenstern A.²¹³Bi-DOTATOC receptor-targeted alpha-radionuclide therapy induces remission in neuroendocrine tumours refractory to beta radiation: a first-in-human experience. *Eur J Nucl Med Mol Imaging*. 2014;**41**(11):2106–2119.
- 233. Parker C, Nilsson S, Heinrich D, Helle SI, O'Sullivan JM, Fosså SD, Chodacki A, Wiechno P, Logue J, Seke M, Widmark A, Johannessen DC, Hoskin P, Bottomley D, James ND, Solberg A, Syndikus I, Kliment J, Wedel S, Boehmer S, Dall'Oglio M, Franzén L, Coleman R, Vogelzang NJ, O'Bryan-Tear CG, Staudacher K, Garcia-Vargas J, Shan M, Bruland OS, Sartor O;

ALSYMPCA Investigators. Alpha emitter radium-223 and survival in metastatic prostate cancer. *N Engl J Med.* 2013;**369**(3):213–223.

- 234. Caplin ME, Pavel M, Ćwikła JB, Phan AT, Raderer M, Sedláčková E, Cadiot G, Wolin EM, Capdevila J, Wall L, Rindi G, Langley A, Martinez S, Blumberg J, Ruszniewski P, CLARINET Investigators. Lanreotide in metastatic enteropancreatic neuroendocrine tumors. N Engl J Med. 2014;**371**(3):224–233.
- 235. Walls GV, Stevenson M, Soukup BS, Lines KE, Grossman AB, Schmid HA, Thakker RV. Pasireotide therapy of multiple endocrine neoplasia type 1– associated neuroendocrine tumors (NETs) in female mice deleted for an Men1 allele improves survival and reduces tumor progression. *Endocrinology*. 2016;**157**(5):1789–1798.
- 236. Dombi E, Baldwin A, Marcus LJ, Fisher MJ, Weiss B, Kim A, Whitcomb P, Martin S, Aschbacher-Smith LE, Rizvi TA, Wu J, Ershler R, Wolters P, Therrien J, Glod J, Belasco JB, Schorry E, Brofferio A, Starosta AJ, Gillespie A, Doyle AL, Ratner N, Widemann BC. Activity of selumetinib in neurofibromatosis type 1–related plexiform neurofibromas. N Engl J Med. 2016;**375**(26):2550–2560.
- 237. Sherman SI, Clary DO, Elisei R, Schlumberger MJ, Cohen EE, Schöffski P, Wirth LJ, Mangeshkar M, Aftab DT, Brose MS. Correlative analyses of RET and RAS mutations in a phase 3 trial of cabozantinib in patients with progressive, metastatic medullary thyroid cancer. *Cancer.* 2016;**122**(24):3856–3864.
- 238. Postow MA, Chesney J, Pavlick AC, Robert C, Grossmann K, McDermott D, Linette GP, Meyer N, Giguere JK, Agarwala SS, Shaheen M, Ernstoff MS, Minor D, Salama AK, Taylor M, Ott PA, Rollin LM, Horak C, Gagnier P, Wolchok JD, Hodi FS. Nivolumab and ipilimumab versus ipilimumab in untreated melanoma. N Engl J Med. 2015;**372**(21): 2006–2017.
- 239. Brahmer J, Reckamp KL, Baas P, Crinò L, Eberhardt WE, Poddubskaya E, Antonia S, Pluzanski A, Vokes EE, Holgado E, Waterhouse D, Ready N, Gainor J, Arén Frontera O, Havel L, Steins M, Garassino MC, Aerts JG, Domine M, Paz-Ares L, Reck M, Baudelet C, Harbison CT, Lestini B, Spigel DR. Nivolumab versus docetaxel in advanced squamous-cell non-small-cell lung cancer. N Engl J Med. 2015;**373**(2):123–135.
- 240. Snyder A, Makarov V, Merghoub T, Yuan J, Zaretsky JM, Desrichard A, Walsh LA, Postow MA, Wong P, Ho TS, Hollmann TJ, Bruggeman C, Kannan K, Li Y, Elipenahli C, Liu C, Harbison CT, Wang L, Ribas A, Wolchok JD, Chan TA. Genetic basis for clinical response to CTLA-4 blockade in melanoma. N Engl J Med. 2014;**371**(23):2189–2199.
- 241. Le DT, Durham JN, Smith KN, Wang H, Bartlett BR, Aulakh LK, Lu S, Kemberling H, Wilt C, Luber BS, Wong F, Azad NS, Rucki AA, Laheru D, Donehower R, Zaheer A, Fisher GA, Crocenzi TS, Lee JJ, Greten TF, Duffy AG, Ciombor KK, Eyring AD, Lam BH, Joe A, Kang SP, Holdhoff M, Danilova L, Cope L, Meyer C, Zhou S, Goldberg RM, Armstrong DK, Bever KM, Fader AN, Taube J, Housseau F, Spetzler D, Xiao N, Pardoll DM, Papadopoulos N, Kinzler KW, Eshleman JR, Vogelstein B, Anders RA, Diaz LA, Jr. Mismatch repair deficiency predicts response of solid tumors to PD-1 blockade. *Science.* 2017;**357**(6349):409–413.
- 242. Leja J, Yu D, Nilsson B, Gedda L, Zieba A, Hakkarainen T, Åkerström G, Öberg K, Giandomenico V, Essand M. Oncolytic adenovirus modified with somatostatin motifs for selective infection of neuroendocrine tumor cells. *Gene Ther*. 2011;**18**(11):1052–1062.
- 243. Mandal R, Chan TA. Personalized oncology meets immunology: the path toward precision immunotherapy. *Cancer Discov.* 2016;**6**(7):703–713.

- 244. Bahougne T, Imperiale A, Averous G, Chabrier G, Burnichon N, Gimenez-Roqueplo AP, Dali-Youcef N, Libe R, Baudin E, Roy C, Lang H, Kessler L. Successful response to pegylated interferon alpha in a patient with recurrent paraganglioma. *Endocr Relat Cancer.* 2017;24(2):L7–L11.
- 245. Fojo T. Precision oncology: a strategy we were not ready to deploy. Semin Oncol. 2016;**43**(1):9–12.
- 246. Prahallad A, Sun C, Huang S, Di Nicolantonio F, Salazar R, Zecchin D, Beijersbergen RL, Bardelli A, Bernards R. Unresponsiveness of colon cancer to BRAF(V600E) inhibition through feedback activation of EGFR. *Nature*. 2012;**483**(7387):100–103.
- McGranahan N, Swanton C. Biological and therapeutic impact of intratumor heterogeneity in cancer evolution [published correction appears in Cancer Cell 2015;28(1):141]. *Cancer Cell*. 2015;**27**(1):15–26.
- 248. Flynn A, Dwight T, Benn D, Deb S, Colebatch AJ, Fox S, Harris J, Duncan EL, Robinson B, Hogg A, Ellul J, To H, Duong C, Miller JA, Yates C, James P, Trainer A, Gill AJ, Clifton-Bligh R, Hicks RJ, Tothill RW. Cousins not twins: intratumoural and intertumoural heterogeneity in syndromic neuroendocrine tumours. J Pathol. 2017;**242**(3):273–283.
- Neal JW, Gainor JF, Shaw AT. Developing biomarkerspecific end points in lung cancer clinical trials. *Nat Rev Clin Oncol.* 2015;**12**(3):135–146.
- Barbolosi D, Ciccolini J, Lacarelle B, Barlési F, André N. Computational oncology: mathematical modelling of drug regimens for precision medicine. *Nat Rev Clin Oncol.* 2016;**13**(4):242–254.
- 251. Herold CJ, Lewin JS, Wibmer AG, Thrall JH, Krestin GP, Dixon AK, Schoenberg SO, Geckle RJ, Muellner A, Hricak H. Imaging in the age of precision medicine: summary of the proceedings of the 10th Biannual Symposium of the International Society for Strategic Studies in Radiology. *Radiology*. 2016;**279**(1):226–238.
- 252. Kantarjian H, Yu PP. Artificial intelligence, big data, and cancer. JAMA Oncol. 2015;1(5):573–574.
- Astrom K, Cohen JE, Willett-Brozick JE, Aston CE, Baysal BE. Altitude is a phenotypic modifier in hereditary paraganglioma type 1: evidence for an oxygensensing defect. *Hum Genet.* 2003;**113**(3):228–237.
- Arias-Stella J, Valcarcel J. The human carotid body at high altitudes. *Pathol Microbiol (Basel)*. 1973;**39**(3): 292–297.
- Arias-Stella J, Valcarcel J. Chief cell hyperplasia in the human carotid body at high altitudes; physiologic and pathologic significance. *Hum Pathol.* 1976;7(4):361–373.
- 256. Opotowsky AR, Moko LE, Ginns J, Rosenbaum M, Greutmann M, Aboulhosn J, Hageman A, Kim Y, Deng LX, Grewal J, Zaidi AN, Almansoori G, Oechslin E, Earing M, Landzberg MJ, Singh MN, Wu F, Vaidya A. Pheochromocytoma and paraganglioma in cyanotic congenital heart disease. J Clin Endocrinol Metab. 2015; 100(4):1325–1334.
- Her YF, Nelson-Holte M, Maher LJ III. Oxygen concentration controls epigenetic effects in models of familial paraganglioma. *PLoS One*. 2015;**10**(5):e0127471.
- 258. Kim E, Wright MJ, Sioson L, Novos T, Gill AJ, Benn DE, White C, Dwight T, Clifton-Bligh RJ. Utility of the succinate: fumarate ratio for assessing SDH dysfunction in different tumor types. *Mol Genet Metab Rep.* 2016;**10**:45–49.

Acknowledgments

We thank Ms. Katherine Wolf for carefully reviewing the manuscript, and we are grateful to all the patients who inspired us throughout the writing process. This review was conceived and partially written during an exchange between the US National Institutes of Health by J.C., which was generously supported by the Paradifference Foundation (http://www.paradifference.org).

Financial Support: This work was supported in part by the Eunice Kennedy Shriver National Institutes of Child Health and Human Development of the National Institutes of Health in Bethesda, Maryland. J.C.'s research position was funded by Akademiska Sjukhuset, Uppsala, Sweden.

Author contributions: J.C., D.T., and K.P. made substantial contributions to the content of this article, wrote the manuscript, and reviewed or edited all drafts before submission.

Correspondence and Reprint Requests: Joakim Crona, MD, PhD, Department of Medical Sciences, Uppsala University, Akademiska Sjukhuset, Ing 78, 75185 Uppsala, Sweden. E-mail: joakim.crona@medsci.uu.se or Karel Pacak, MD, PhD, DSc, FACE, Senior Investigator, Chief, Section on Medical Neuroendocrinology Head, Developmental Endocrine Oncology and Genetics Affinity Group, Professor of Medicine Eunice Kennedy Shriver NICHD, NIH, Building 10, CRC, Room 1E-3140, 10 Center Drive MSC-1109 Bethesda, Maryland 20892. karel@mail.nih.gov.

Disclosure Summary: The authors have nothing to disclose.

Abbreviations

AJCC, American Joint Committee on Cancer, CI, confidence interval; CT, computed tomography; CVD, cyclophosphamide, vincristine, and dacarbazine; DOTATATE, tetraazacyclododecane tetraacetic acid–octreotate; GAPP, grading system for adrenal PCC and PGL; GIST, gastrointestinal stromal tumor; HIF, hypoxiainducible factor; HN, head and neck; MD, moderately differentiated; MEN2, multiple endocrine neoplasia type 2; MIBG, metaiodobenzylguanidine; MRI, magnetic resonance imaging NF1, neurofibromatosis type 1; NIH, National Institutes of Health; OMIM, Online Mendelian Inheritance in Man; PASS, PCC of Adrenal Gland Scaled Score; PCC, pheochromocytoma; PD, poorly differentiated; PET, positron emission tomography; PPGL, pheochromocytoma and paraganglioma; PGL, paraganglioma; PRRT, peptide receptor radionuclide therapy; SPECT, singlephoton emission computed tomography; SSTR, somatostatin receptor; TCA, tricarboxylic acid; TCGA, The Cancer Genome Atlas; VHL, von Hippel–Lindau; WD, well-differentiated; WHO, World Health Organization.